Anatomical Landmarks

Maxillary Right Lateral Incisor

anatomical crown

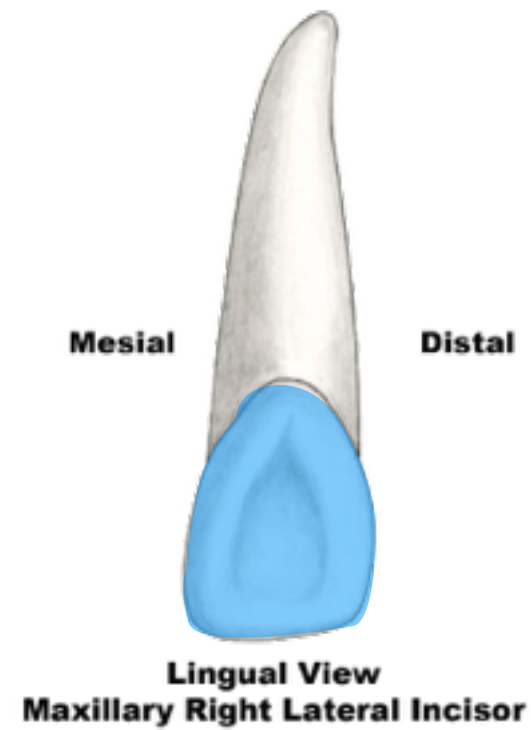

F.D.I. 12
Universal 7
Palmer 2

Anatomical Landmarks

Maxillary Right Lateral Incisor

**cervical line or
cemento-enamel
junction or CEJ**

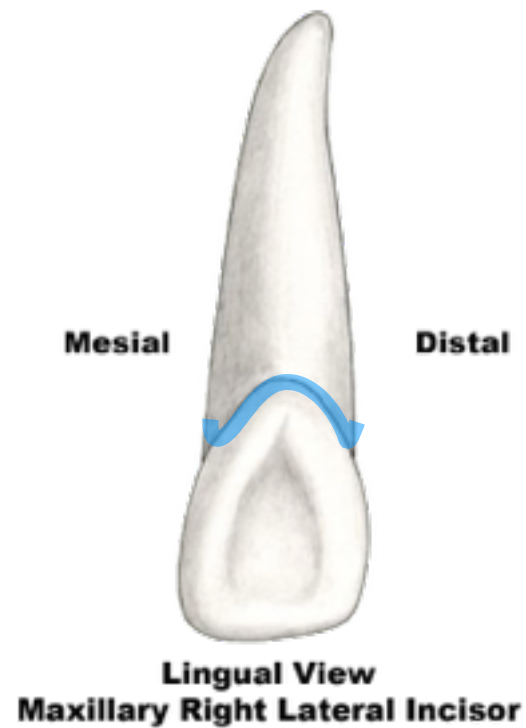

F.D.I. 12
Universal 7
Palmer 2

Anatomical Landmarks

Maxillary Right Lateral Incisor

anatomical root

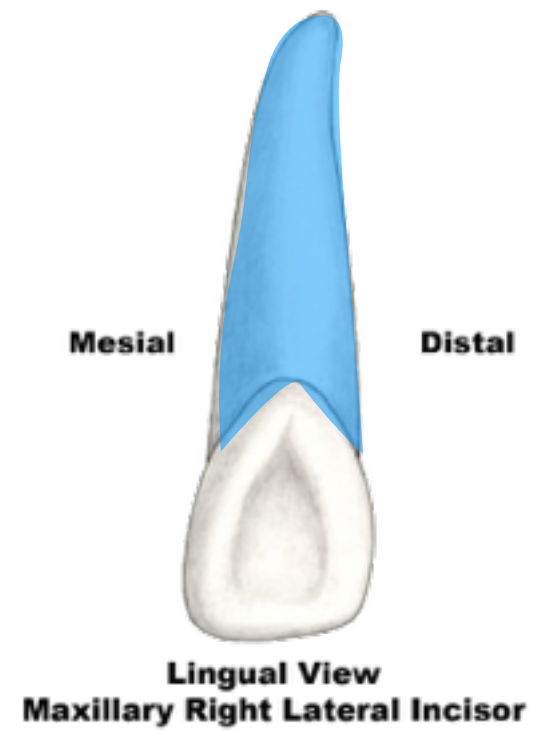

F.D.I. 12
Universal 7
Palmer 2

Anatomical Landmarks

Maxillary Right Lateral Incisor

apex of root

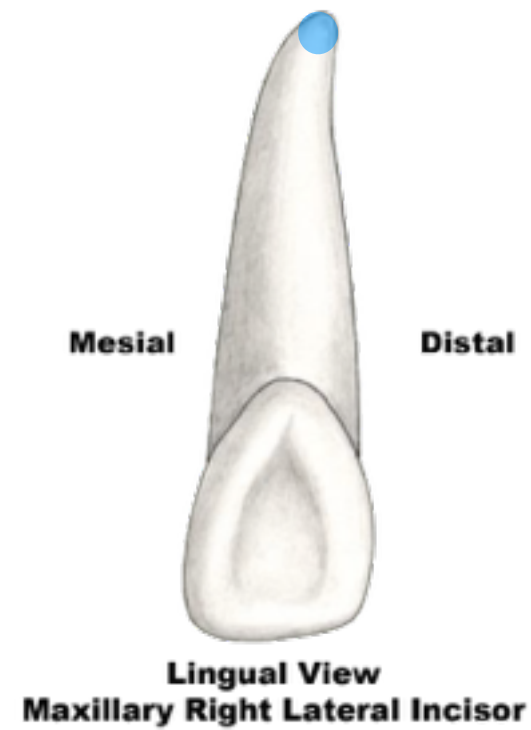

F.D.I. 12
Universal 7
Palmer 2

Anatomical Landmarks

Maxillary Right Lateral Incisor

mesial marginal ridge

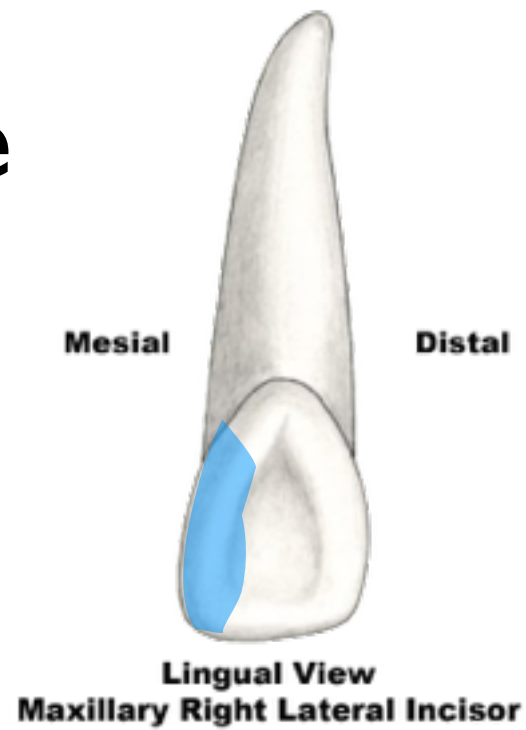

F.D.I. 12
Universal 7
Palmer 2

Anatomical Landmarks

Maxillary Right Lateral Incisor

distal marginal ridge

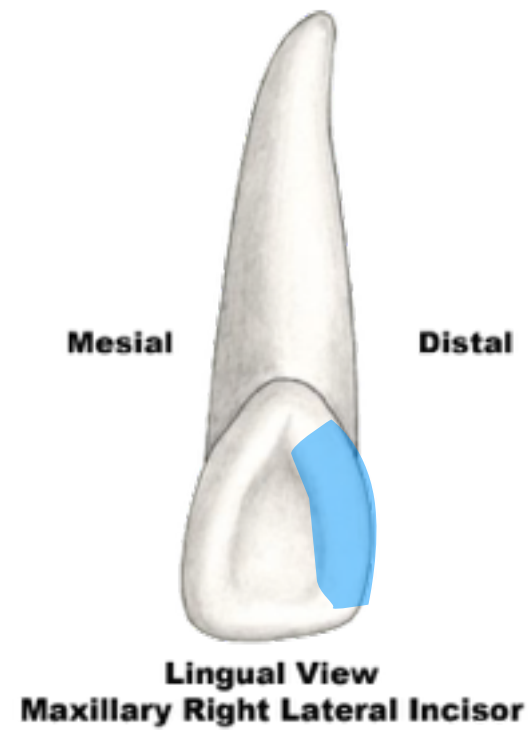

F.D.I. 12
Universal 7
Palmer 2

Anatomical Landmarks

Maxillary Right Lateral Incisor

cingulum

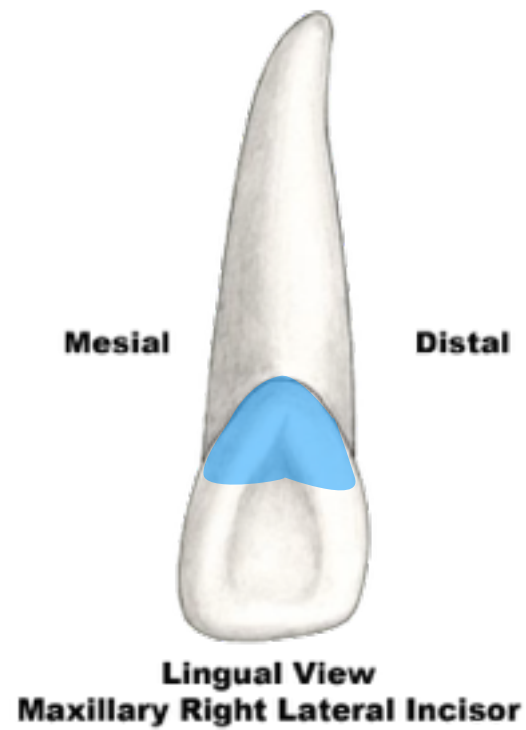

F.D.I. 12
Universal 7
Palmer 2

Anatomical Landmarks

Maxillary Right Lateral Incisor

lingual ridge

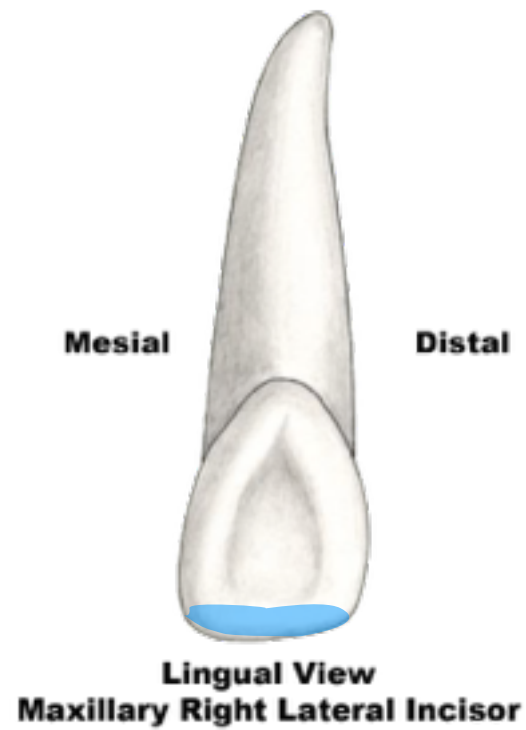

F.D.I. 12
Universal 7
Palmer 2

Anatomical Landmarks

Maxillary Right Lateral Incisor

lingual fossa

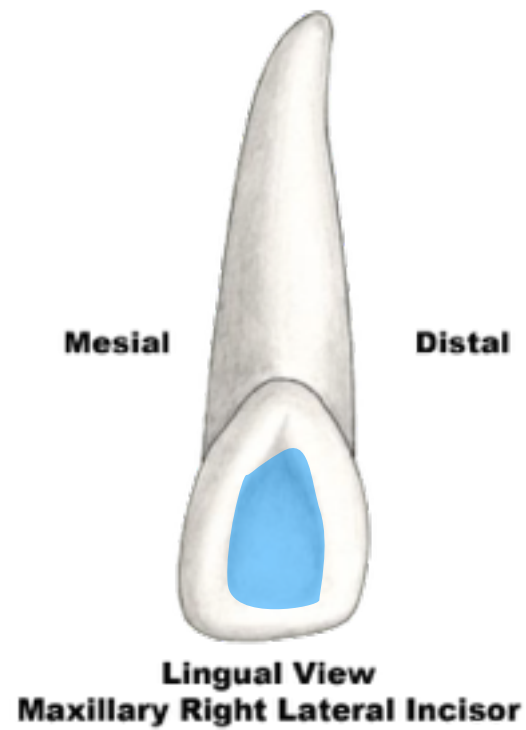

F.D.I. 12
Universal 7
Palmer 2

Anatomical Landmarks

Maxillary Right Lateral Incisor

mesial crest of
curvature

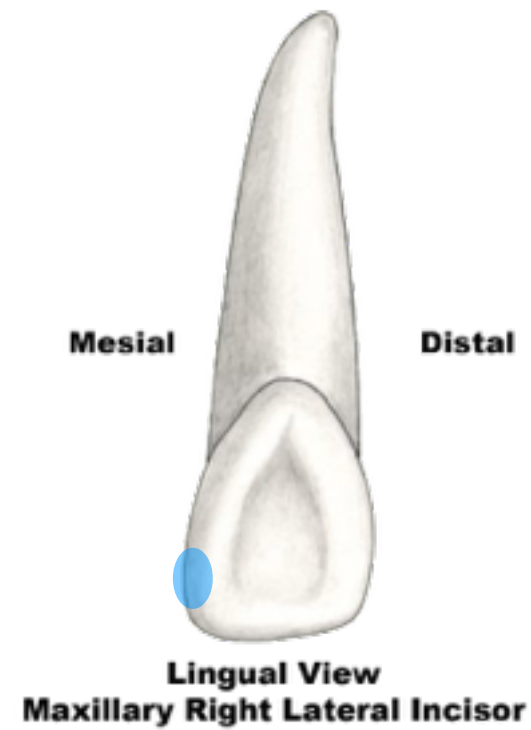

F.D.I. 12
Universal 7
Palmer 2

Anatomical Landmarks

Maxillary Right Lateral Incisor

distal crest of
curvature

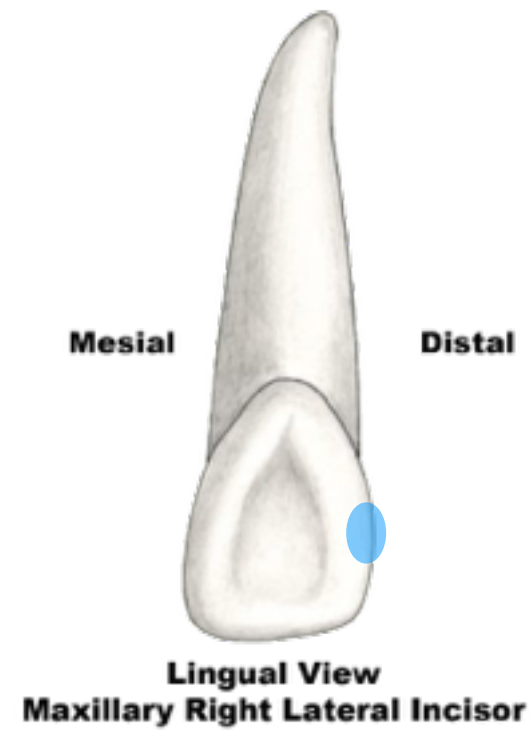

F.D.I. 12
Universal 7
Palmer 2

Anatomical Landmarks

Maxillary Right Lateral Incisor

incisal ridge



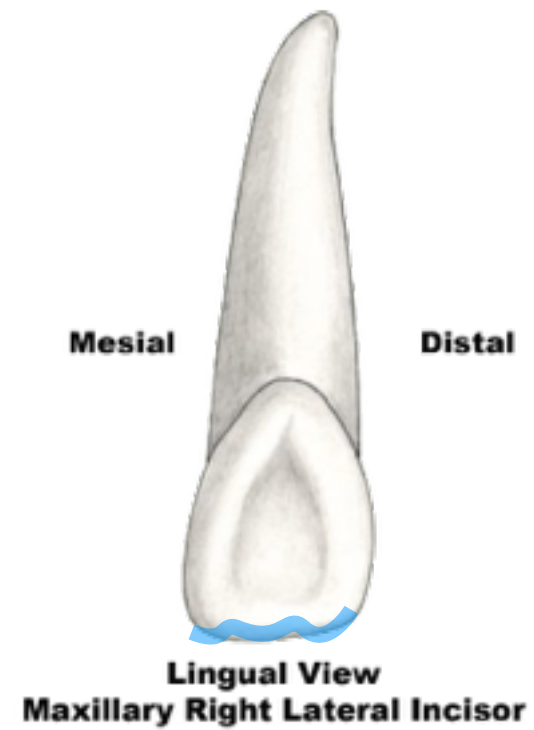

F.D.I. 12
Universal 7
Palmer 2