# Anatomical Landmarks

## Maxillary Right Lateral Incisor

anatomical crown



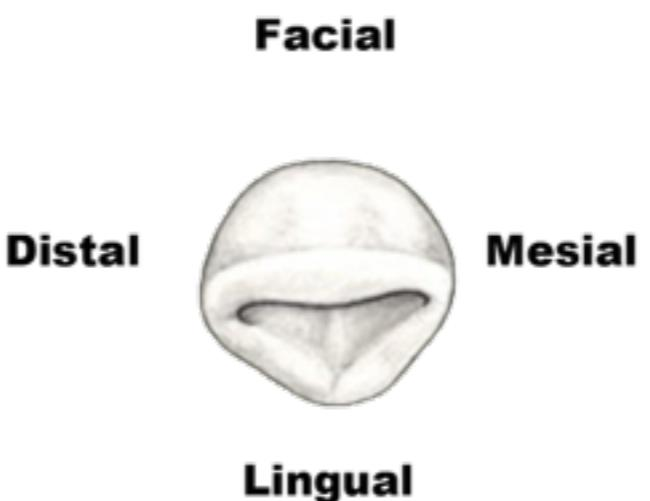

F.D.I. 12  
Universal 7  
Palmer 21

**Incisal View**  
**Maxillary Right Lateral Incisor**

# Anatomical Landmarks

## Maxillary Right Lateral Incisor

anatomical crown



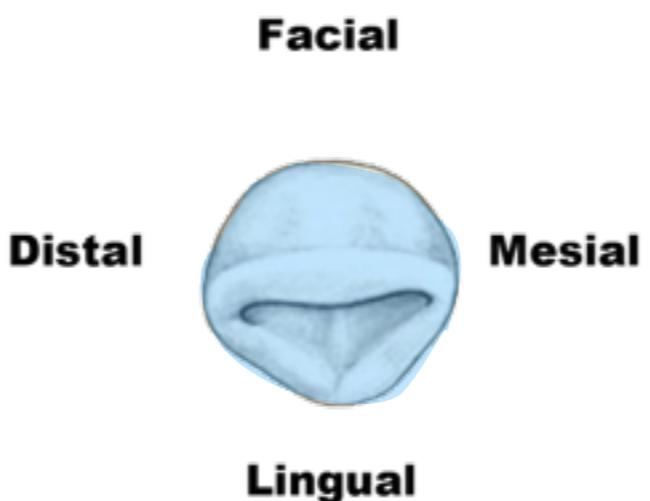

F.D.I. 12  
Universal 7  
Palmer 21

**Incisal View**  
**Maxillary Right Lateral Incisor**

# Anatomical Landmarks

## Maxillary Right Lateral Incisor

middle labial lobe



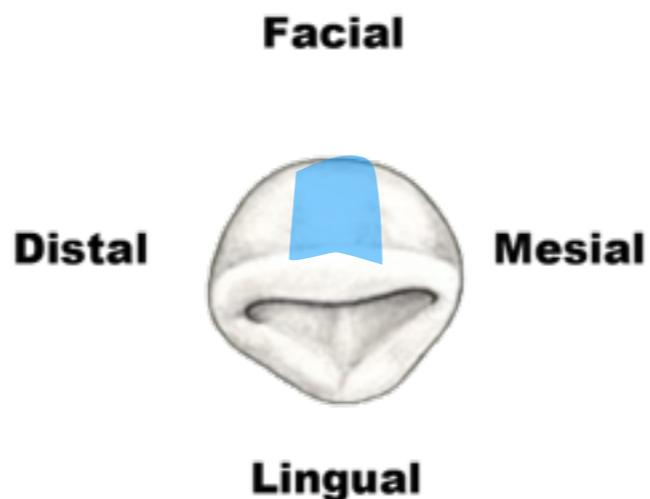

F.D.I. 12  
Universal 7  
Palmer 2

**Incisal View**  
**Maxillary Right Lateral Incisor**

# Anatomical Landmarks

## Maxillary Right Lateral Incisor

**mesiolabial lobe**



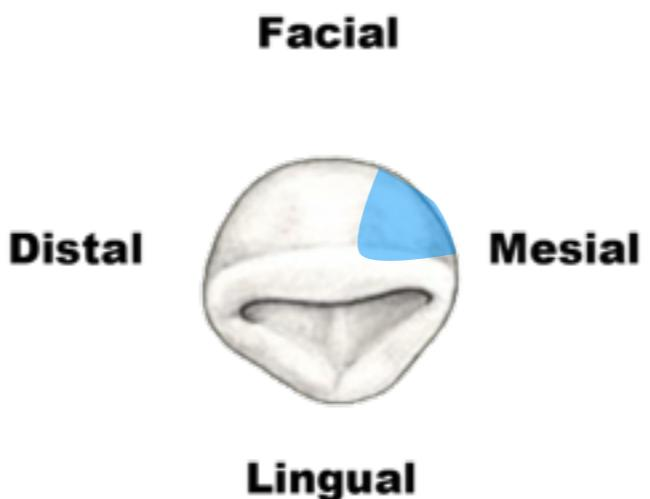

F.D.I. 12  
Universal 7  
Palmer 21

**Incisal View**  
**Maxillary Right Lateral Incisor**

# Anatomical Landmarks

## Maxillary Right Lateral Incisor

**distolabial lobe**



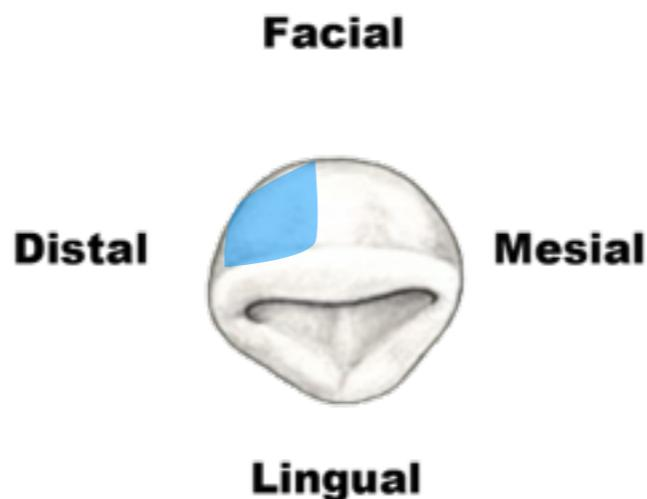

F.D.I. 12  
Universal 7  
Palmer 21

**Incisal View**  
**Maxillary Right Lateral Incisor**

# Anatomical Landmarks

## Maxillary Right Lateral Incisor

mesiolabial  
developmental  
depression



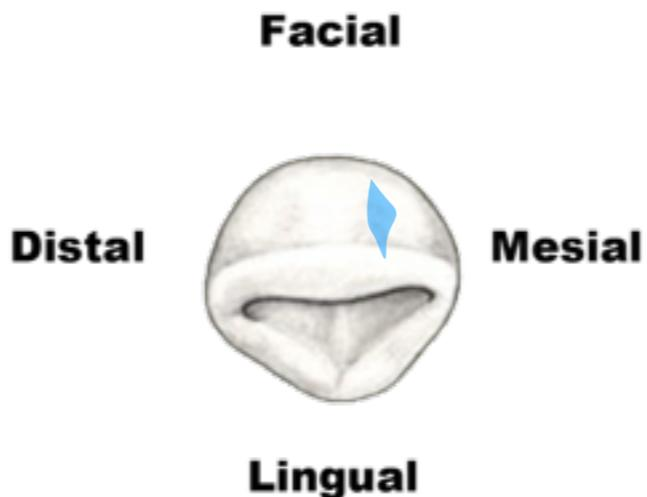

F.D.I. 12  
Universal 7  
Palmer 21

**Incisal View**  
**Maxillary Right Lateral Incisor**

# Anatomical Landmarks

## Maxillary Right Lateral Incisor

distolabial  
developmental  
depression



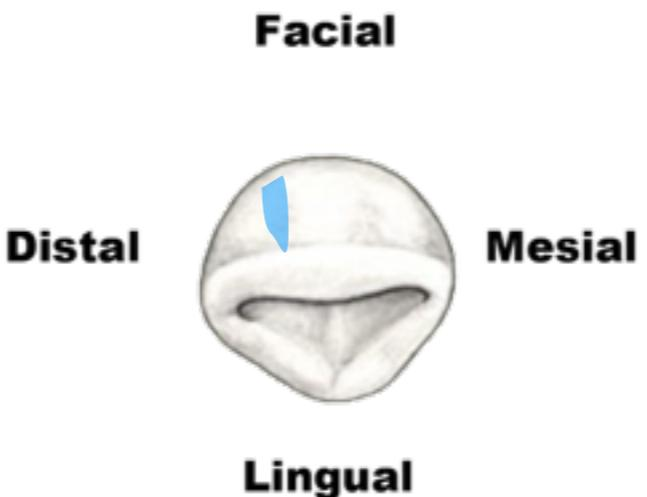

F.D.I. 12  
Universal 7  
Palmer 21

**Incisal View**  
**Maxillary Right Lateral Incisor**

# Anatomical Landmarks

## Maxillary Right Lateral Incisor

mesial marginal ridge



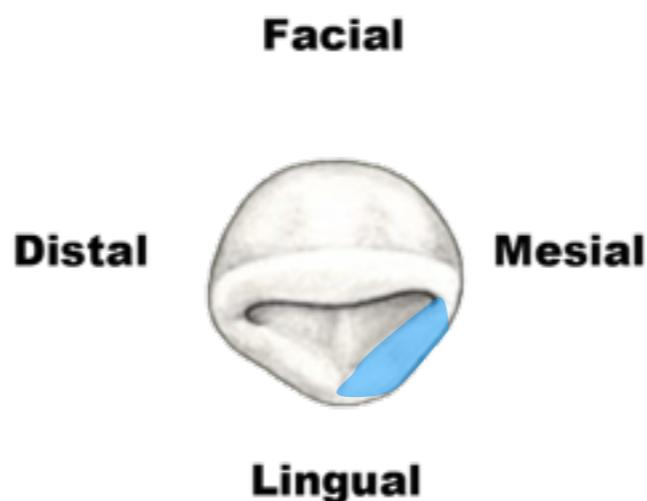

F.D.I. 12  
Universal 7  
Palmer 21

Incisal View  
Maxillary Right Lateral Incisor

# Anatomical Landmarks

## Maxillary Right Lateral Incisor

distal marginal ridge



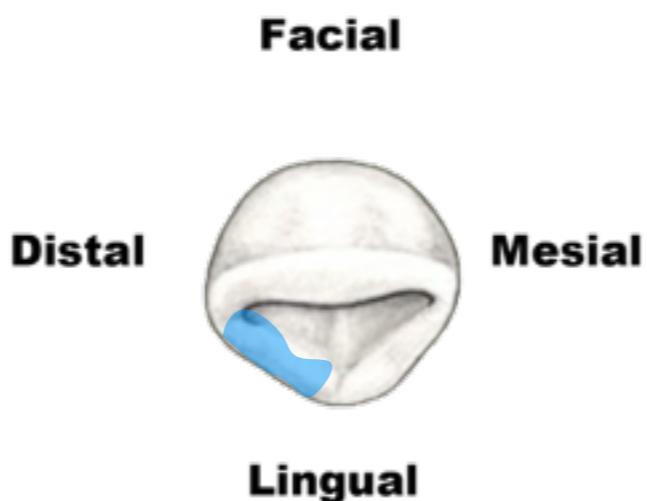

F.D.I. 12  
Universal 7  
Palmer 21

Incisal View  
Maxillary Right Lateral Incisor

# Anatomical Landmarks

## Maxillary Right Lateral Incisor

incisal ridge



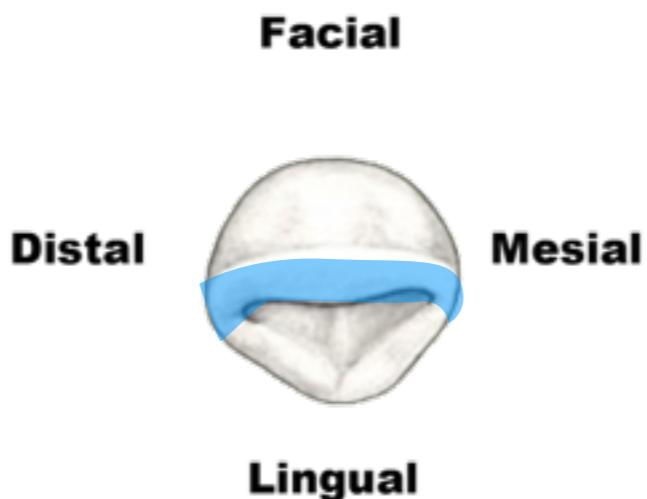

F.D.I. 12  
Universal 7  
Palmer 2

**Incisal View**  
**Maxillary Right Lateral Incisor**

# Anatomical Landmarks

## Maxillary Right Lateral Incisor

cingulum



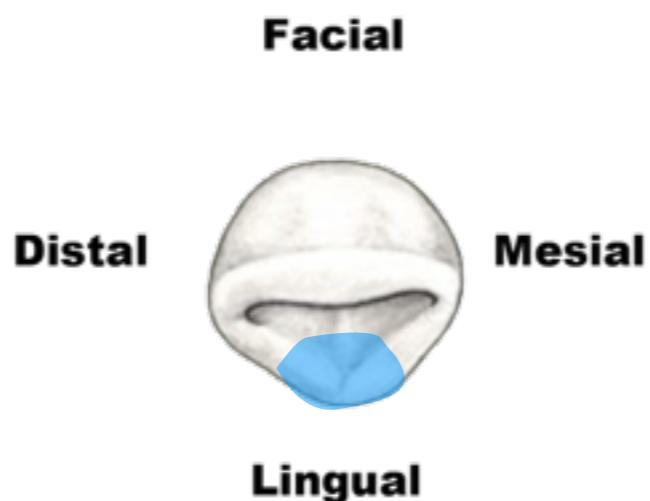

F.D.I. 12  
Universal 7  
Palmer 21

Incisal View  
Maxillary Right Lateral Incisor

# Anatomical Landmarks

## Maxillary Right Lateral Incisor

lingual fossa



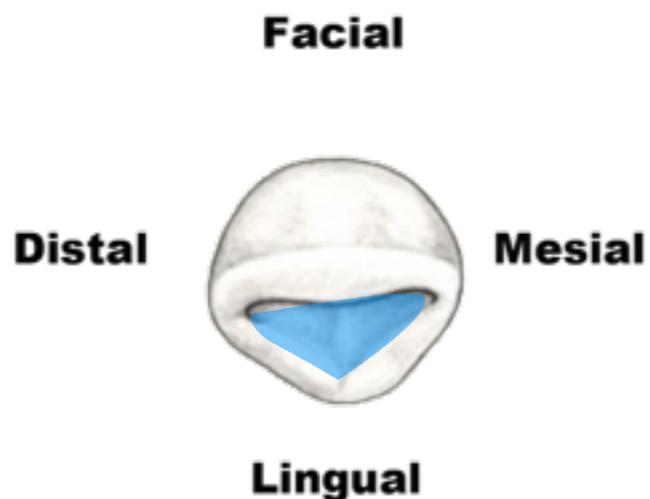

F.D.I. 12  
Universal 7  
Palmer 2

Incisal View  
Maxillary Right Lateral Incisor