Anatomical Landmarks

Maxillary Right Lateral Incisor

anatomical crown

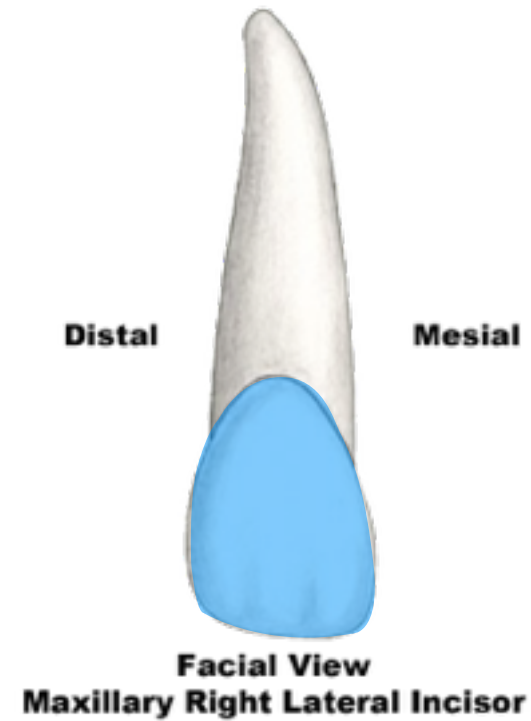

F.D.I. 12
Universal 7
Palmer 2

Anatomical Landmarks

Maxillary Right Lateral Incisor

cervical line or
cemento-enamel
junction or CEJ

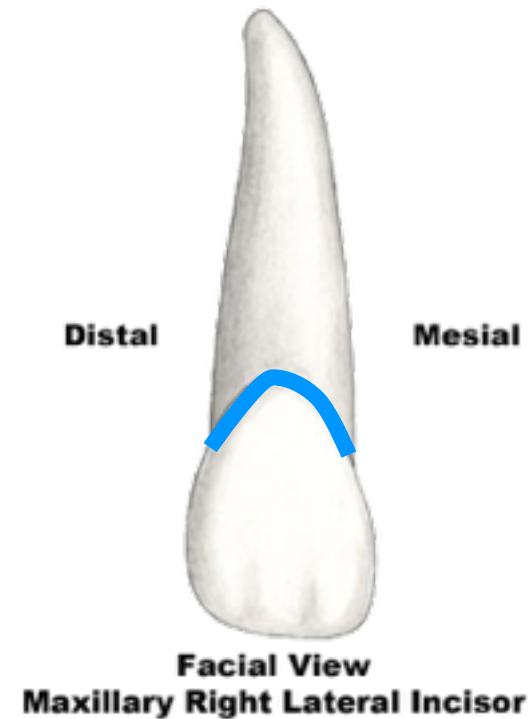

F.D.I. 12
Universal 7
Palmer 2

Anatomical Landmarks

Maxillary Right Lateral Incisor

anatomical root

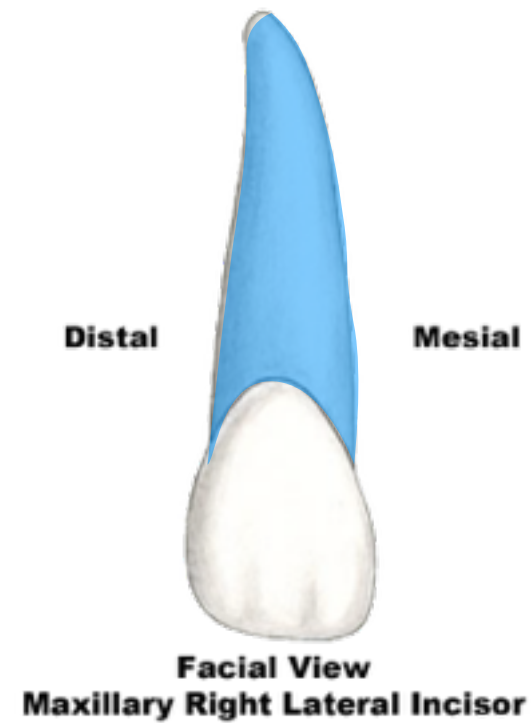

F.D.I. 12
Universal 7
Palmer 2

Anatomical Landmarks

Maxillary Right Lateral Incisor

apex of root

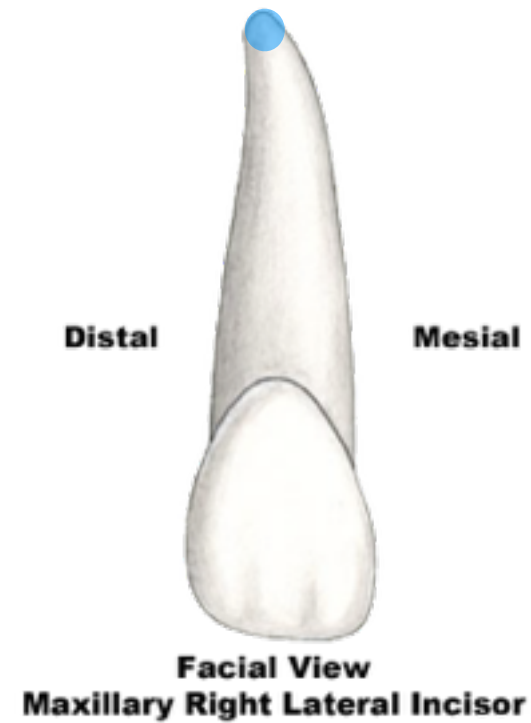

F.D.I. 12
Universal 7
Palmer 2

Anatomical Landmarks

Maxillary Right Lateral Incisor

middle labial lobe

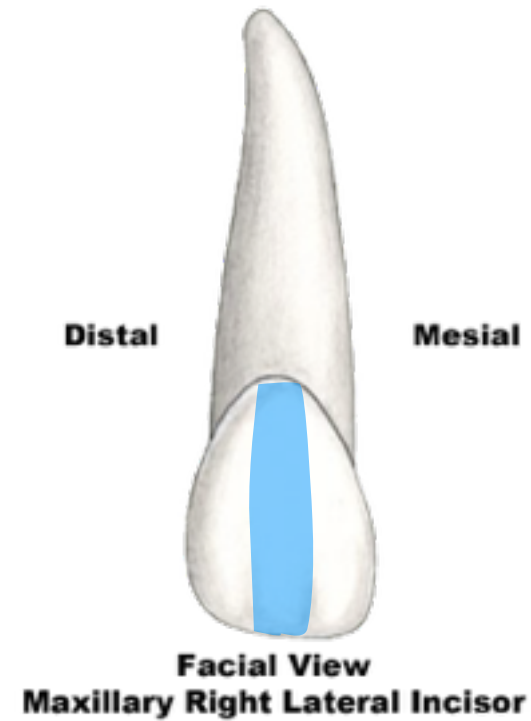

F.D.I. 12
Universal 7
Palmer 2

Anatomical Landmarks

Maxillary Right Lateral Incisor

mesiolabial lobe

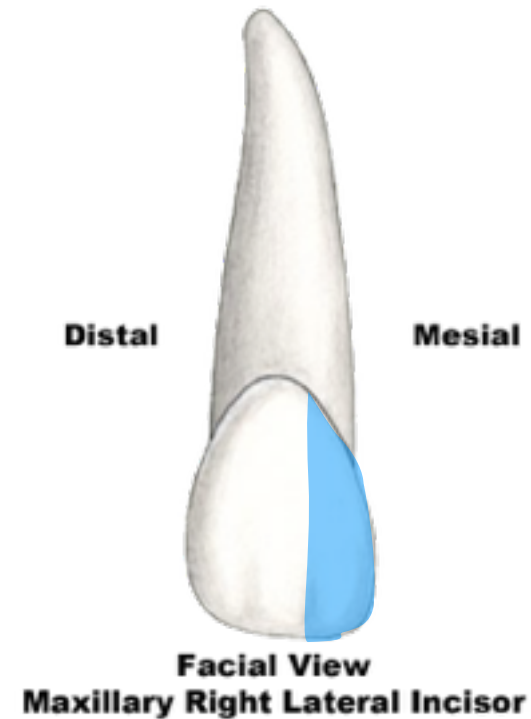

F.D.I. 12
Universal 7
Palmer 2

Anatomical Landmarks

Maxillary Right Lateral Incisor

distolabial lobe

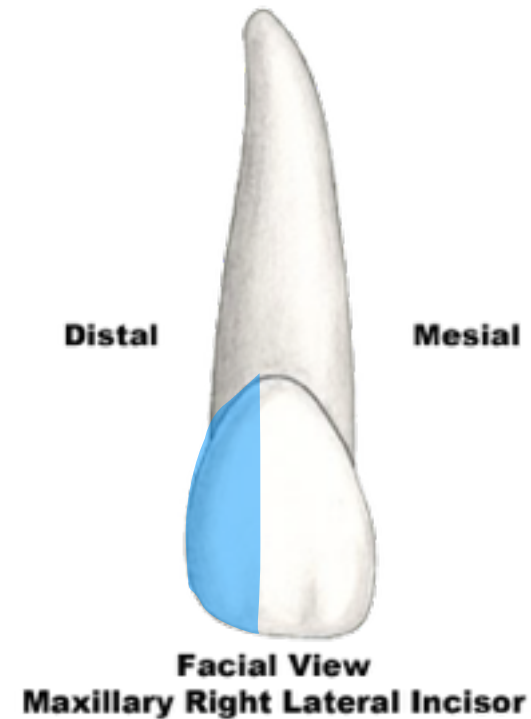

F.D.I. 12
Universal 7
Palmer 2

Anatomical Landmarks

Maxillary Right Lateral Incisor

labial crest of
curvature

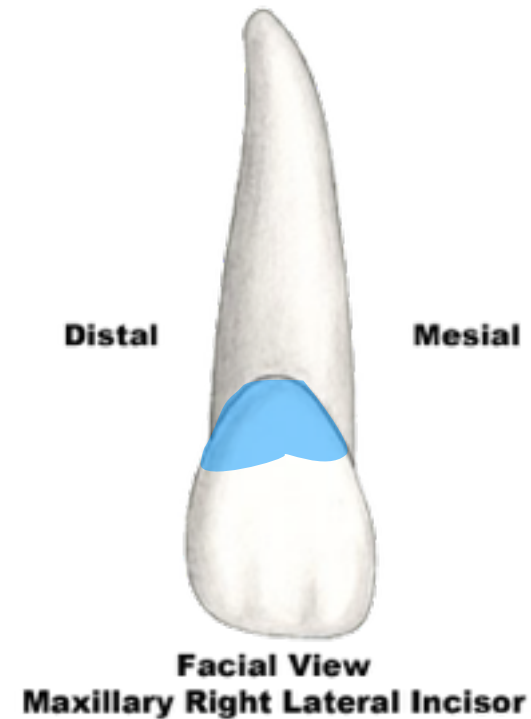

F.D.I. 12
Universal 7
Palmer 2

Anatomical Landmarks

Maxillary Right Lateral Incisor

mesiolabial
developmental
depression

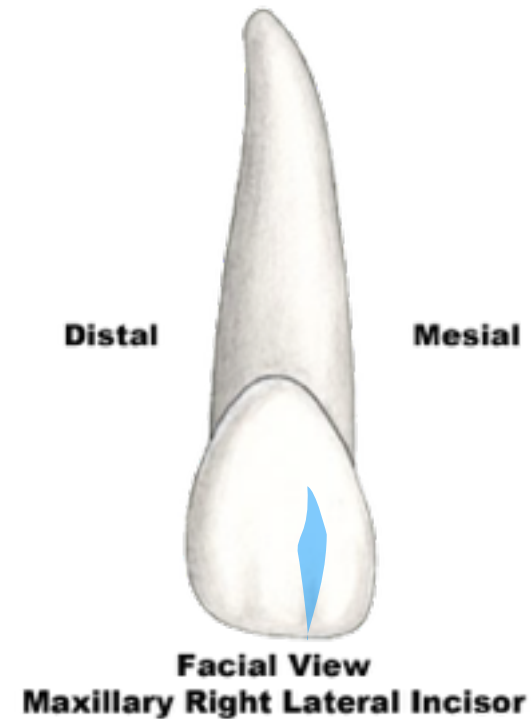

F.D.I. 12
Universal 7
Palmer 2

Anatomical Landmarks

Maxillary Right Lateral Incisor

distolabial
developmental
depression

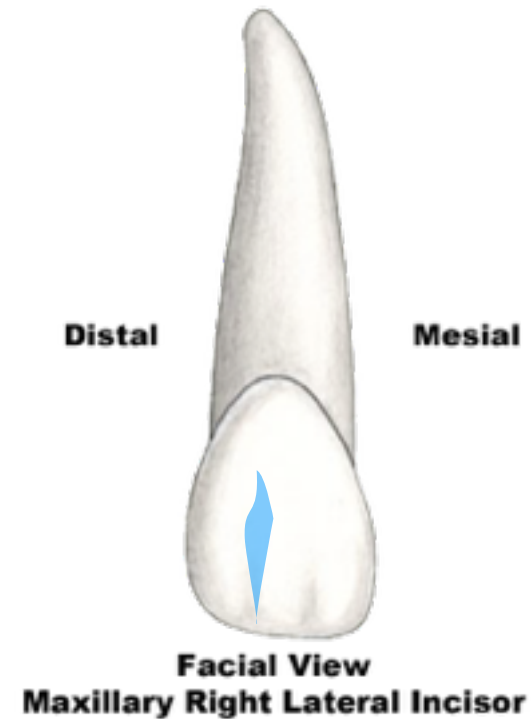

F.D.I. 12
Universal 7
Palmer 2

Anatomical Landmarks

Maxillary Right Lateral Incisor

mesial crest of
curvature

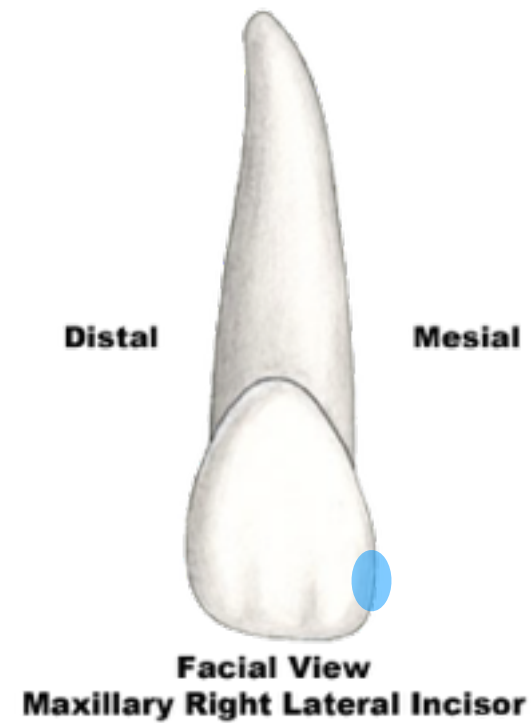

F.D.I. 12
Universal 7
Palmer 2

Anatomical Landmarks

Maxillary Right Lateral Incisor

distal crest of
curvature

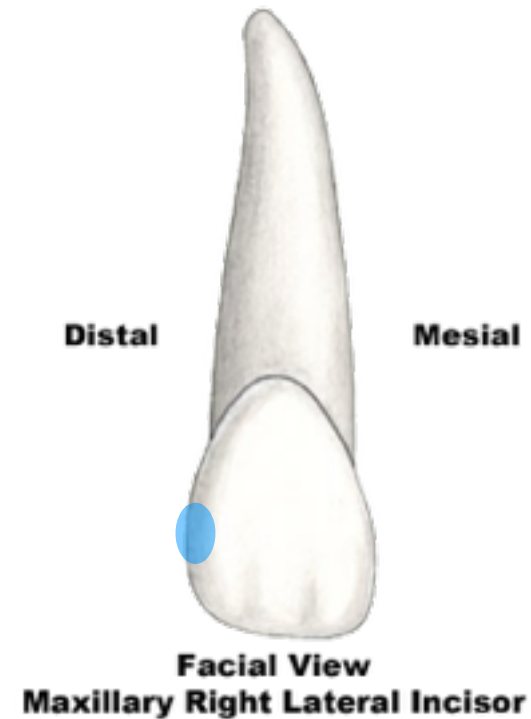

F.D.I. 12
Universal 7
Palmer 2

Anatomical Landmarks

Maxillary Right Lateral Incisor

incisal ridge



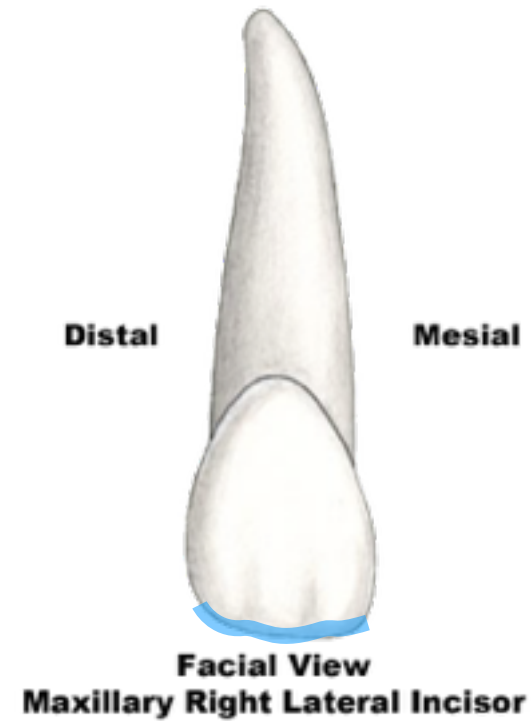

F.D.I. 12
Universal 7
Palmer 2