# Anatomical Landmarks

## Maxillary Right Lateral Incisor

anatomical crown

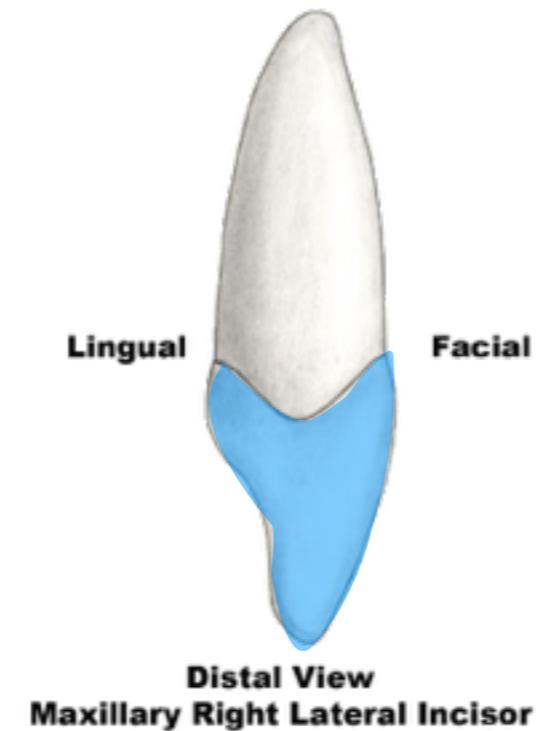

F.D.I. 12  
Universal 7  
Palmer 21

# Anatomical Landmarks

## Maxillary Right Lateral Incisor

cervical line or  
cemento-enamel  
junction or CEJ



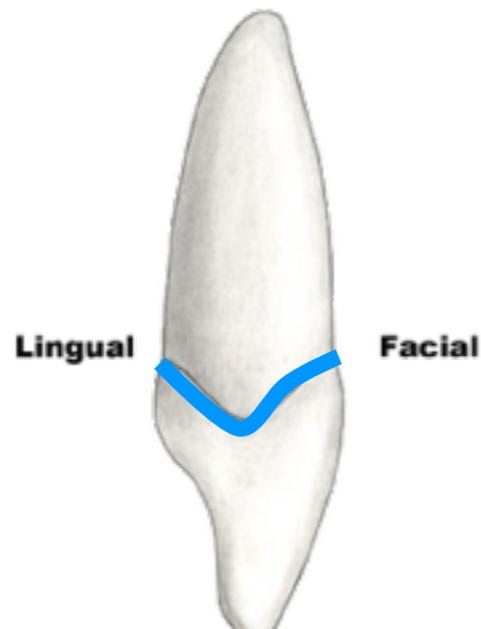

Distal View  
Maxillary Right Lateral Incisor

F.D.I. 12  
Universal 7  
Palmer 21

# Anatomical Landmarks

## Maxillary Right Lateral Incisor

anatomical root



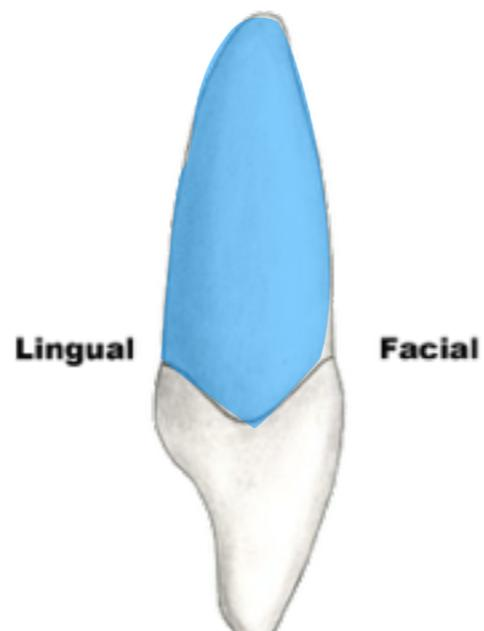

Distal View  
Maxillary Right Lateral Incisor

F.D.I. 12  
Universal 7  
Palmer 2

# Anatomical Landmarks

## Maxillary Right Lateral Incisor

**distolabial lobe**



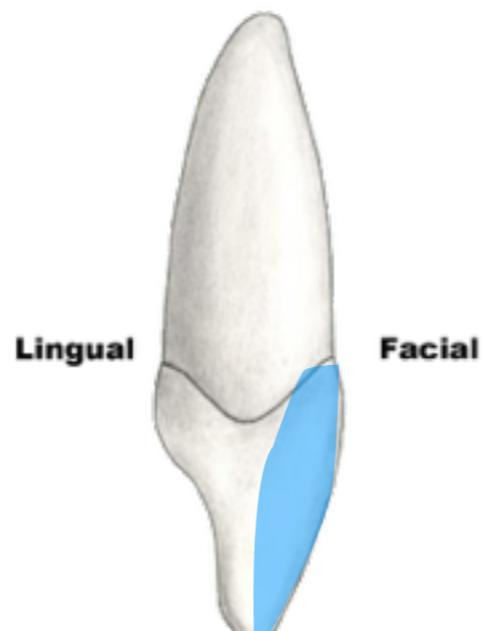

Distal View  
Maxillary Right Lateral Incisor

F.D.I. 12  
Universal 7  
Palmer 2

# Anatomical Landmarks

## Maxillary Right Lateral Incisor

labial crest of  
curvature



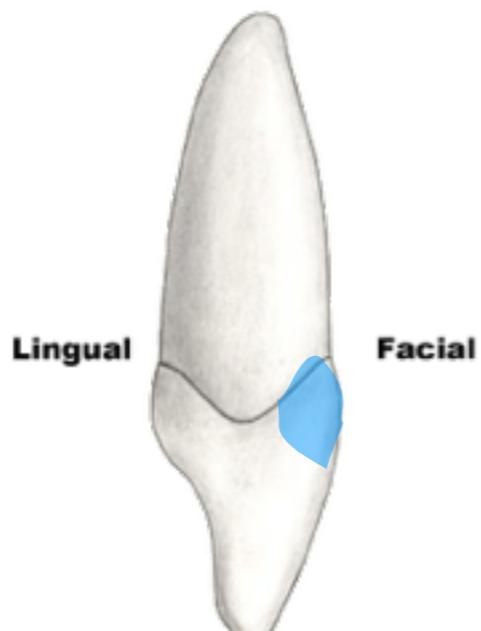

Distal View  
Maxillary Right Lateral Incisor

F.D.I. 12  
Universal 7  
Palmer 2

# Anatomical Landmarks

## Maxillary Right Lateral Incisor

lingual lobe



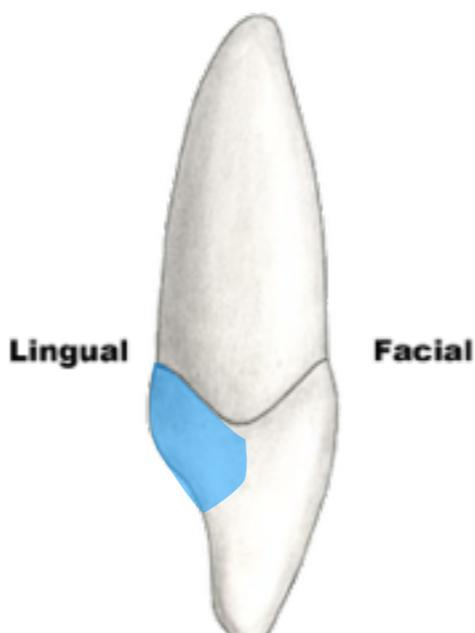

Distal View  
Maxillary Right Lateral Incisor

F.D.I. 12  
Universal 7  
Palmer 2

# Anatomical Landmarks

## Maxillary Right Lateral Incisor

lingual crest of  
curvature



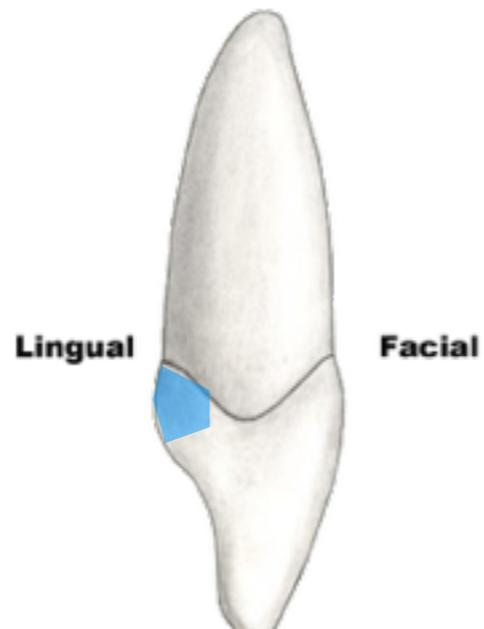

Distal View  
Maxillary Right Lateral Incisor

F.D.I. 12  
Universal 7  
Palmer 2

# Anatomical Landmarks

## Maxillary Right Lateral Incisor

distal crest of curvature



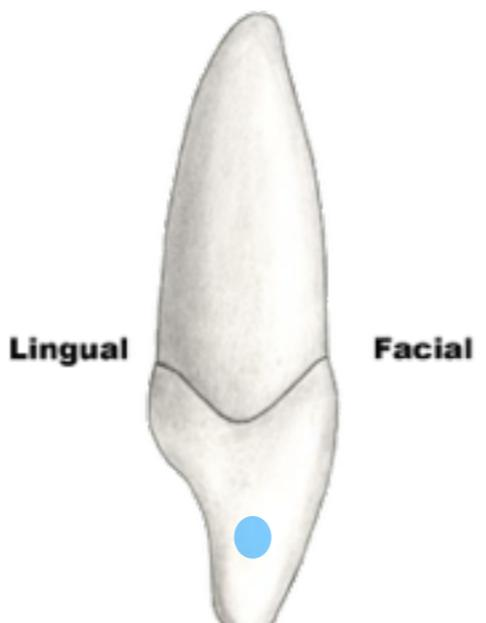

Distal View  
Maxillary Right Lateral Incisor

F.D.I. 12  
Universal 7  
Palmer 2

# Anatomical Landmarks

## Maxillary Right Lateral Incisor

distal marginal ridge



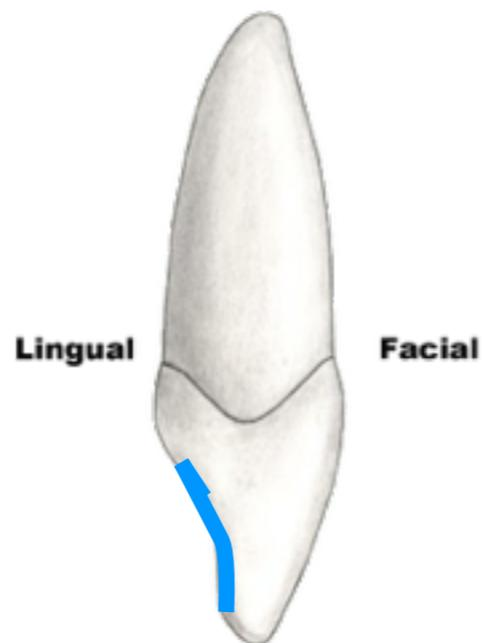

Distal View  
Maxillary Right Lateral Incisor

F.D.I. 12  
Universal 7  
Palmer 2

# Anatomical Landmarks

## Maxillary Right Lateral Incisor

incisal ridge



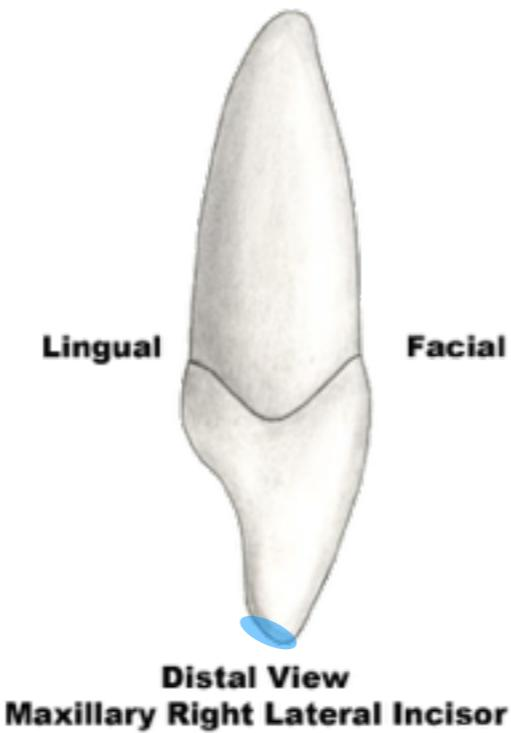

F.D.I. 12  
Universal 7  
Palmer 2