Anatomical Landmarks

Maxillary Right Central Incisor

cervical line or
cemento-enamel
junction or CEJ

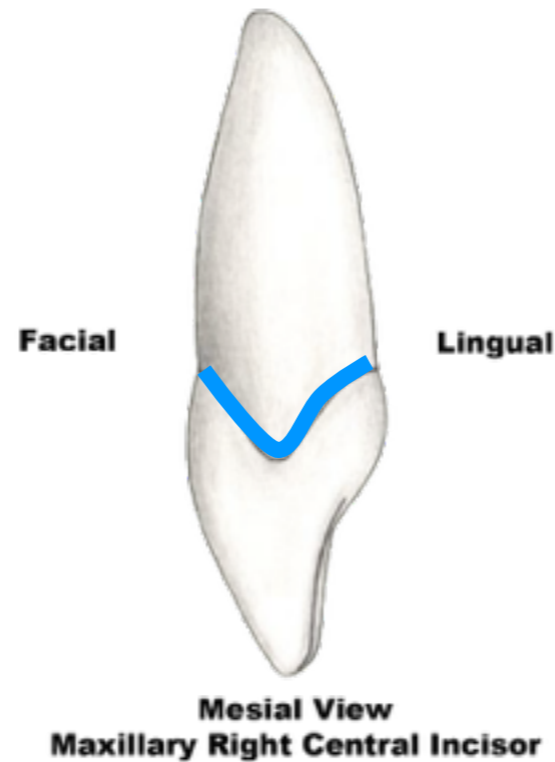

F.D.I. 11
Universal 8
Palmer 11

Anatomical Landmarks

Maxillary Right Central Incisor

anatomical root

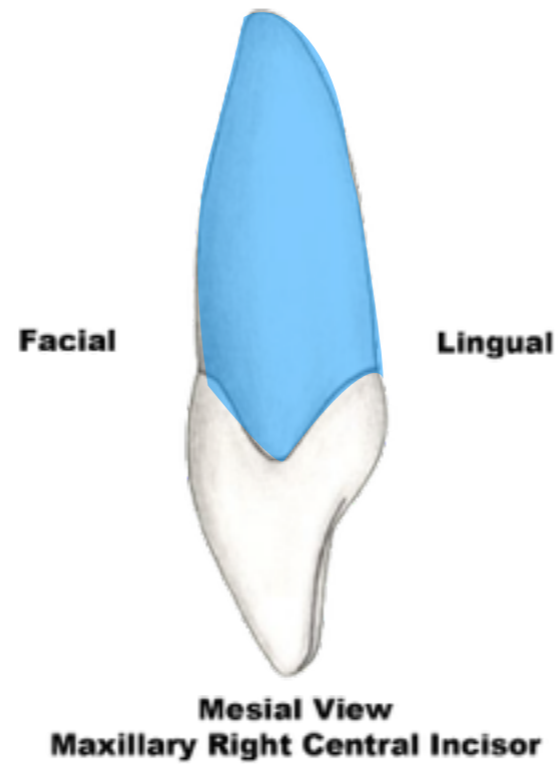

F.D.I. 11
Universal 8
Palmer 11

Anatomical Landmarks

Maxillary Right Central Incisor

mesiolabial lobe

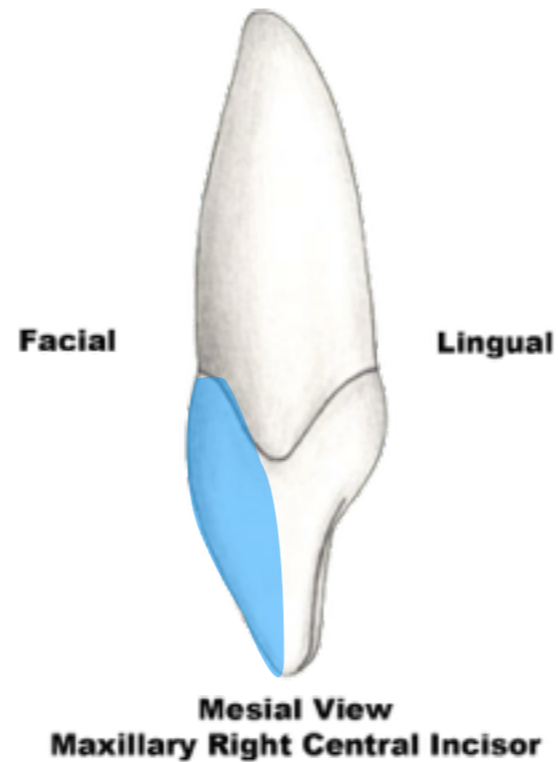

F.D.I. 11
Universal 8
Palmer 11

Anatomical Landmarks

Maxillary Right Central Incisor

labial crest of
curvature

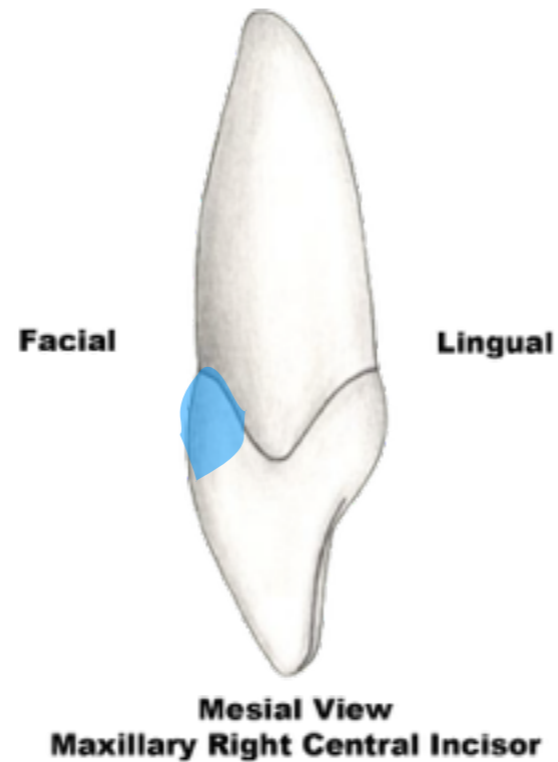

F.D.I. 11
Universal 8
Palmer 11

Anatomical Landmarks

Maxillary Right Central Incisor

lingual lobe

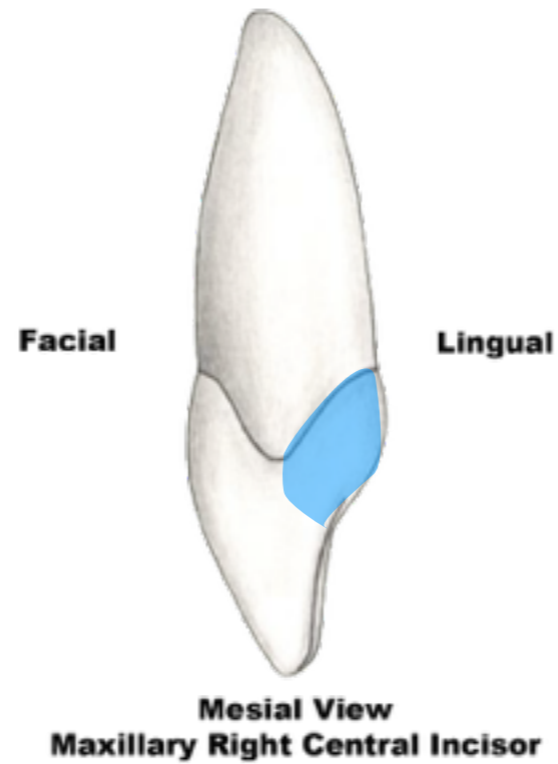

F.D.I. 11
Universal 8
Palmer 11

Anatomical Landmarks

Maxillary Right Central Incisor

lingual crest of
curvature

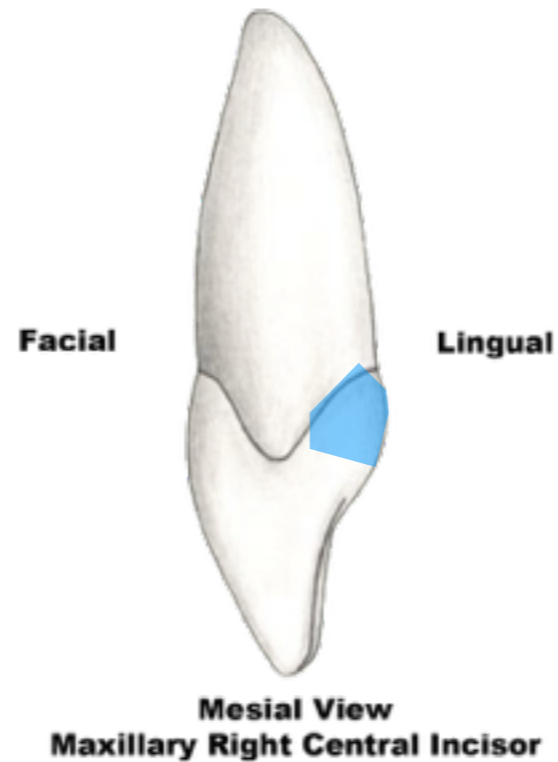

F.D.I. 11
Universal 8
Palmer 11

Anatomical Landmarks

Maxillary Right Central Incisor

mesial crest of
curvature

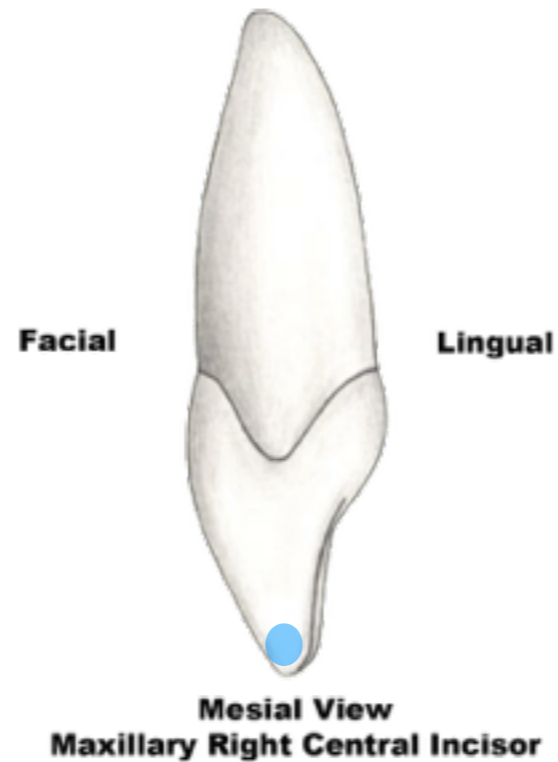

F.D.I. 11
Universal 8
Palmer 11

Anatomical Landmarks

Maxillary Right Central Incisor

mesial marginal ridge

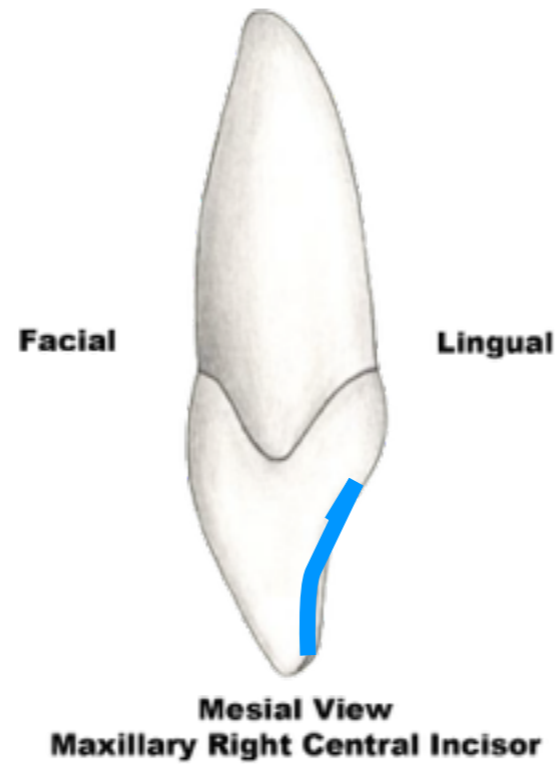

F.D.I. 11
Universal 8
Palmer 11

Anatomical Landmarks

Maxillary Right Central Incisor

incisal ridge



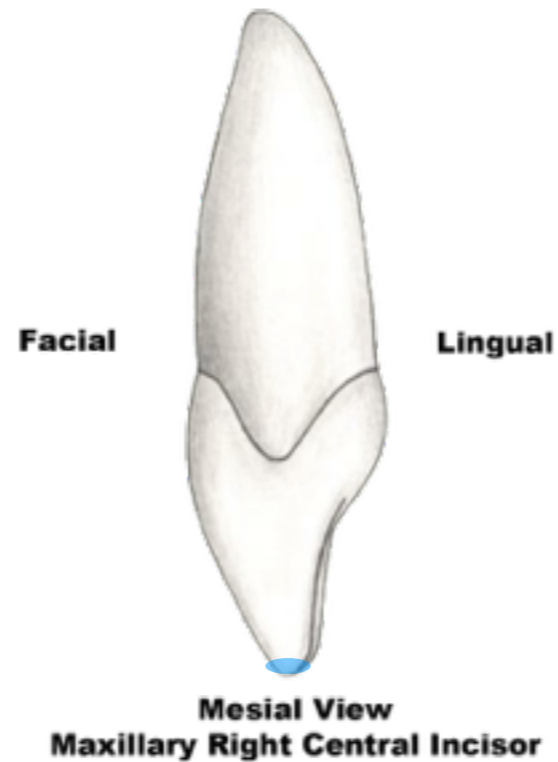

F.D.I. 11
Universal 8
Palmer 11