Anatomical Landmarks

Maxillary Right Central Incisor

anatomical crown

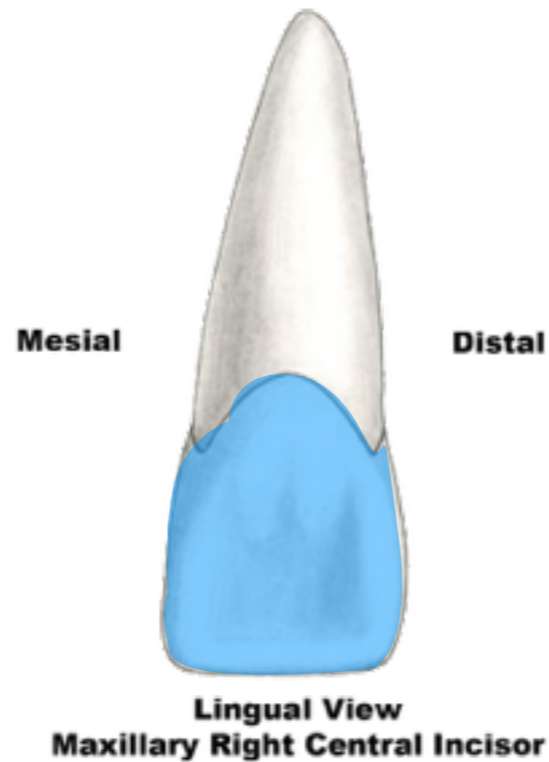

F.D.I. 11
Universal 8
Palmer 11

Anatomical Landmarks

Maxillary Right Central Incisor

cervical line or
cemento-enamel
junction or CEJ

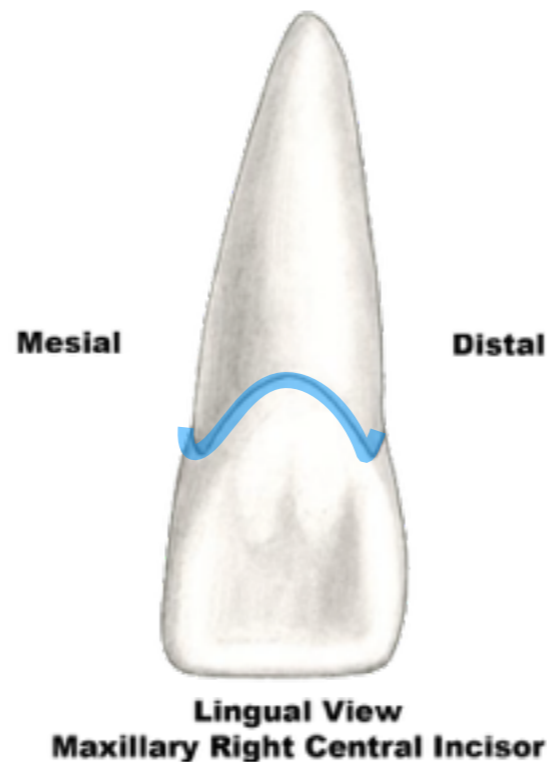

F.D.I. 11
Universal 8
Palmer 11

Anatomical Landmarks

Maxillary Right Central Incisor

anatomical root

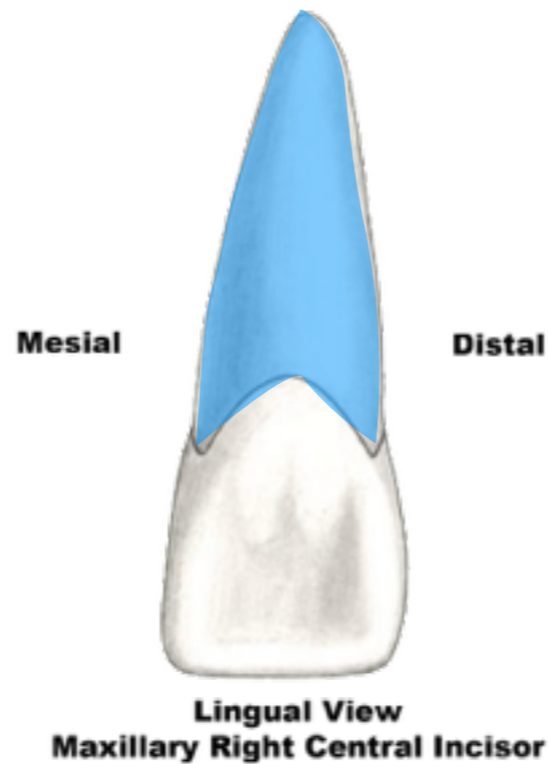

F.D.I. 11
Universal 8
Palmer 11

Anatomical Landmarks

Maxillary Right Central Incisor

apex of root

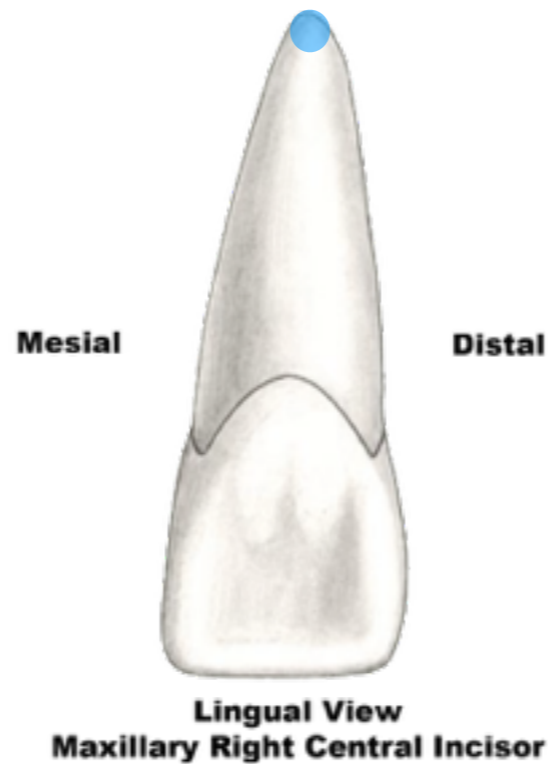

F.D.I. 11
Universal 8
Palmer 11

Anatomical Landmarks

Maxillary Right Central Incisor

mesial marginal ridge

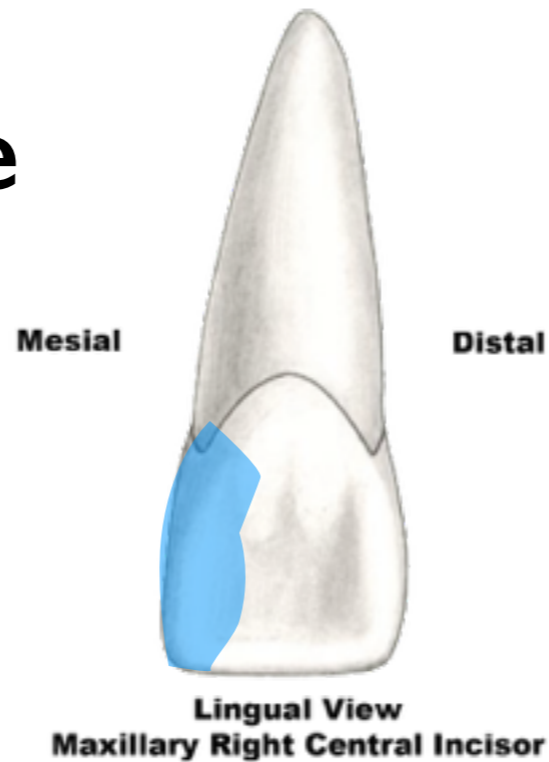

F.D.I. 11
Universal 8
Palmer 11

Anatomical Landmarks

Maxillary Right Central Incisor

distal marginal ridge

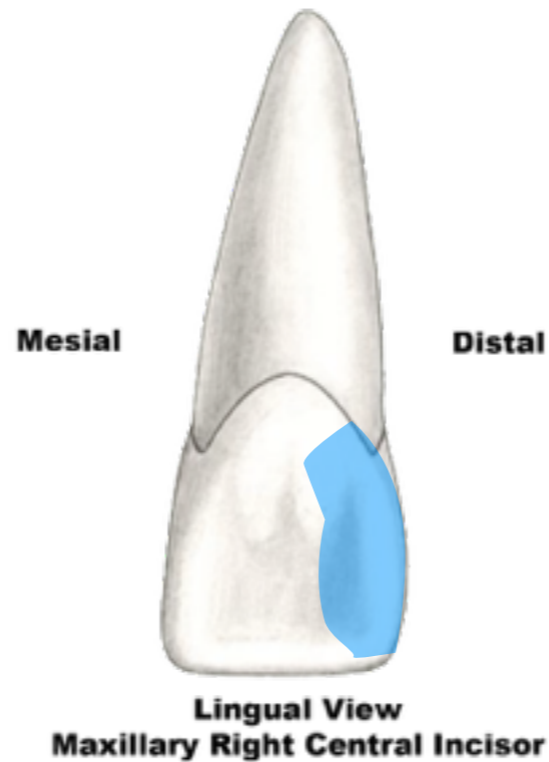

F.D.I. 11
Universal 8
Palmer 11

Anatomical Landmarks

Maxillary Right Central Incisor

cingulum

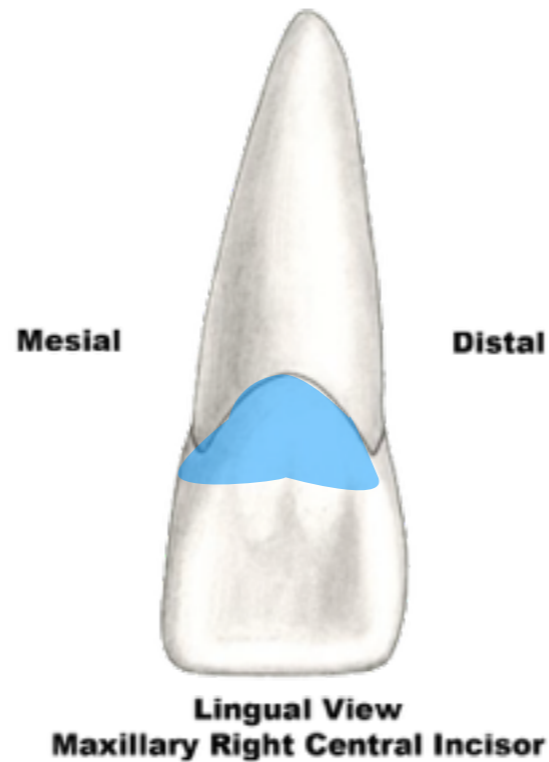

F.D.I. 11
Universal 8
Palmer 11

Anatomical Landmarks

Maxillary Right Central Incisor

lingual ridge

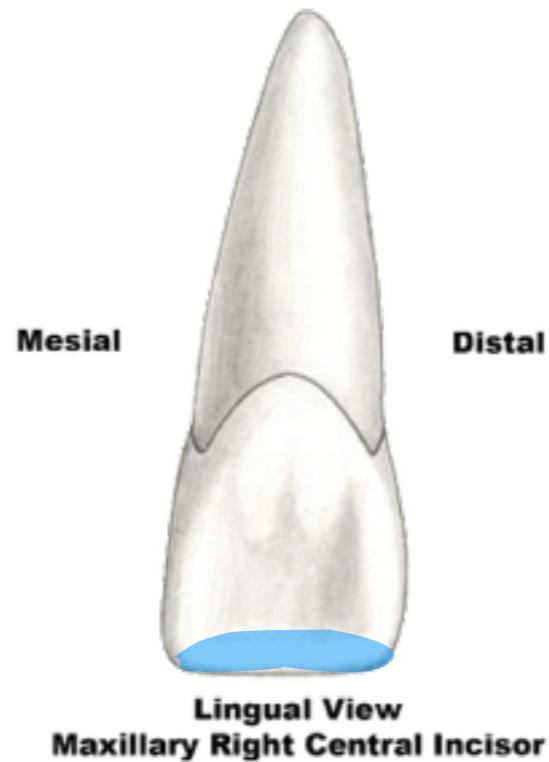

F.D.I. 11
Universal 8
Palmer 11

Anatomical Landmarks

Maxillary Right Central Incisor

lingual fossa

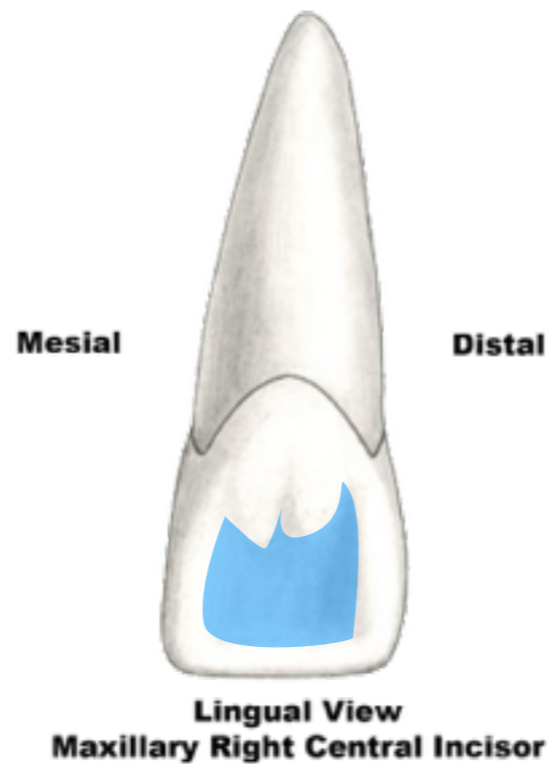

F.D.I. 11
Universal 8
Palmer 11

Anatomical Landmarks

Maxillary Right Central Incisor

mesial crest of
curvature

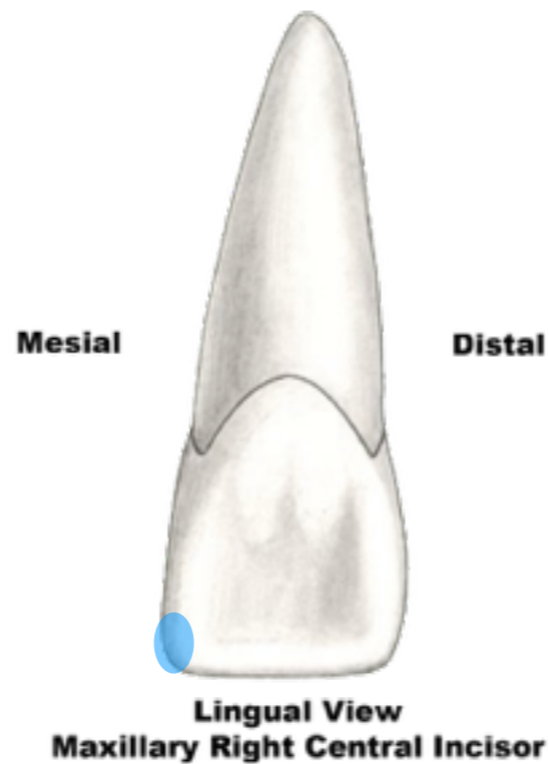

F.D.I. 11
Universal 8
Palmer 11

Anatomical Landmarks

Maxillary Right Central Incisor

distal crest of
curvature

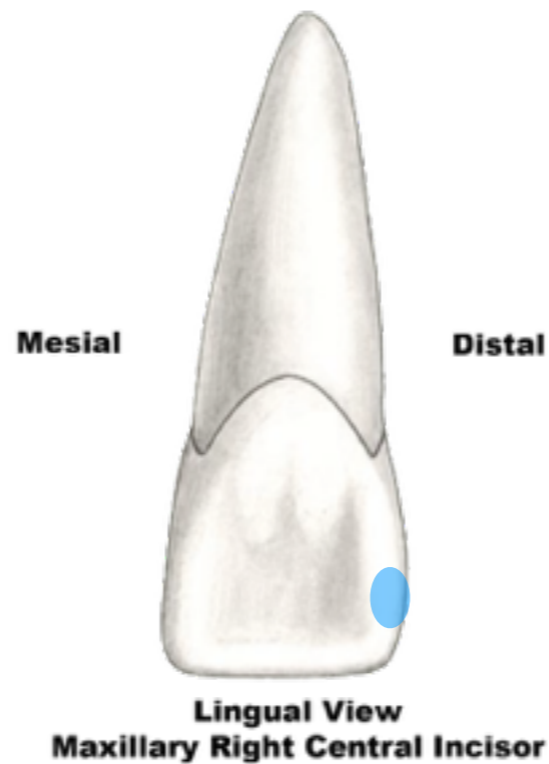

F.D.I. 11
Universal 8
Palmer 11

Anatomical Landmarks

Maxillary Right Central Incisor

incisal ridge



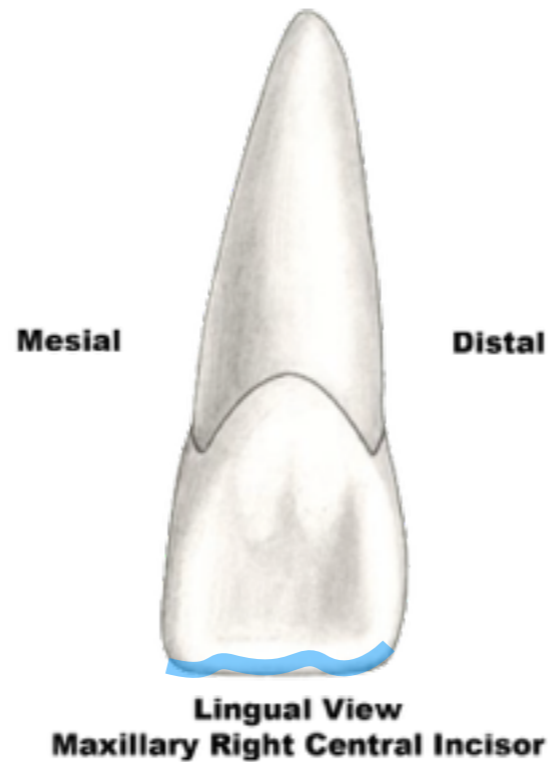

F.D.I. 11
Universal 8
Palmer 11