Anatomical Landmarks

Maxillary Right Central Incisor

anatomical crown

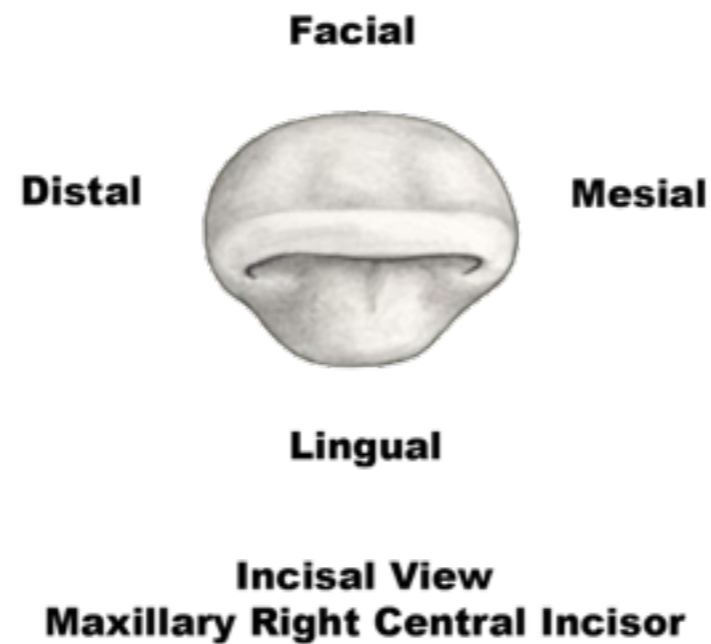

F.D.I. 11
Universal 8
Palmer 11

Anatomical Landmarks

Maxillary Right Central Incisor

anatomical crown

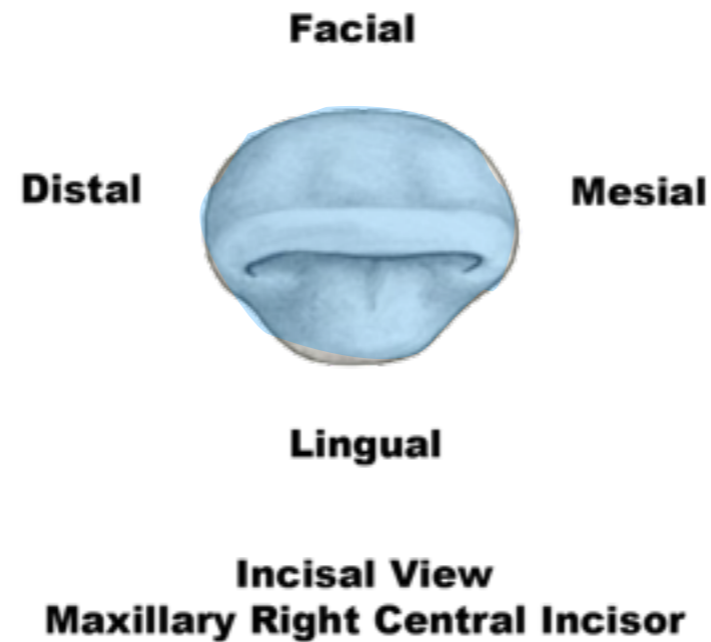

F.D.I. 11
Universal 8
Palmer 11

Anatomical Landmarks

Maxillary Right Central Incisor

middle labial lobe

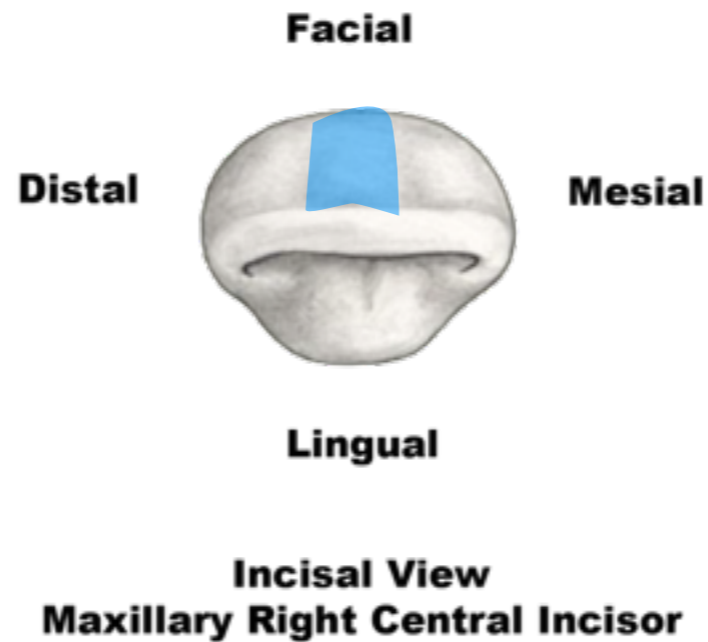

F.D.I. | I
Universal 8
Palmer 1

Anatomical Landmarks

Maxillary Right Central Incisor

mesiolabial lobe

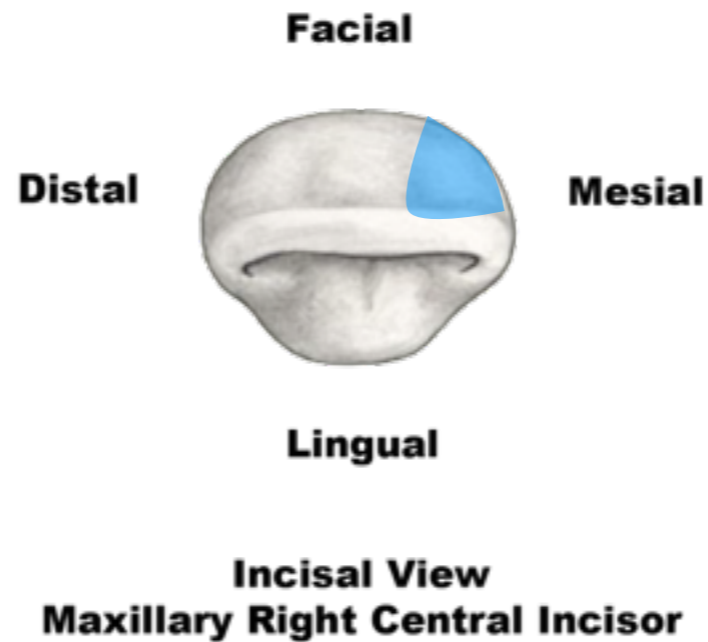

F.D.I. II
Universal 8
Palmer 11

Anatomical Landmarks

Maxillary Right Central Incisor

distolabial lobe

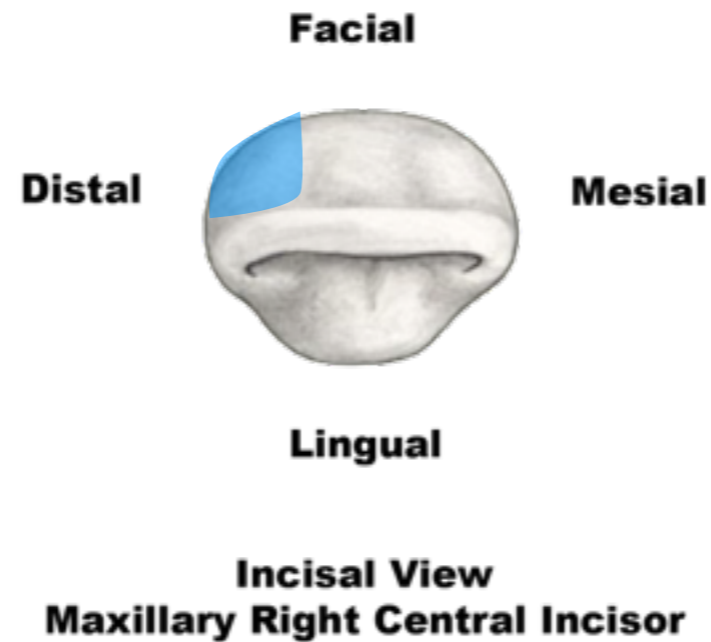

F.D.I. | I
Universal 8
Palmer 1

Anatomical Landmarks

Maxillary Right Central Incisor

mesiolabial
developmental
depression

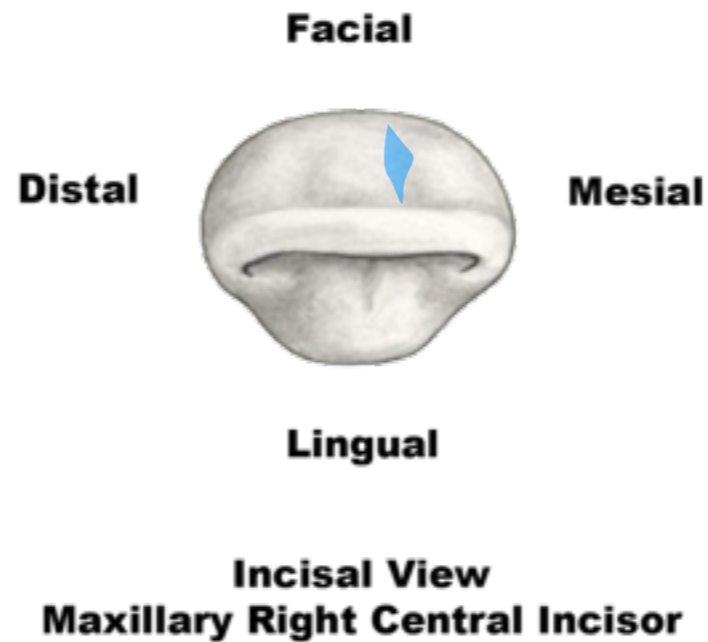

F.D.I. 11
Universal 8
Palmer 11

Anatomical Landmarks

Maxillary Right Central Incisor

distolabial
developmental
depression

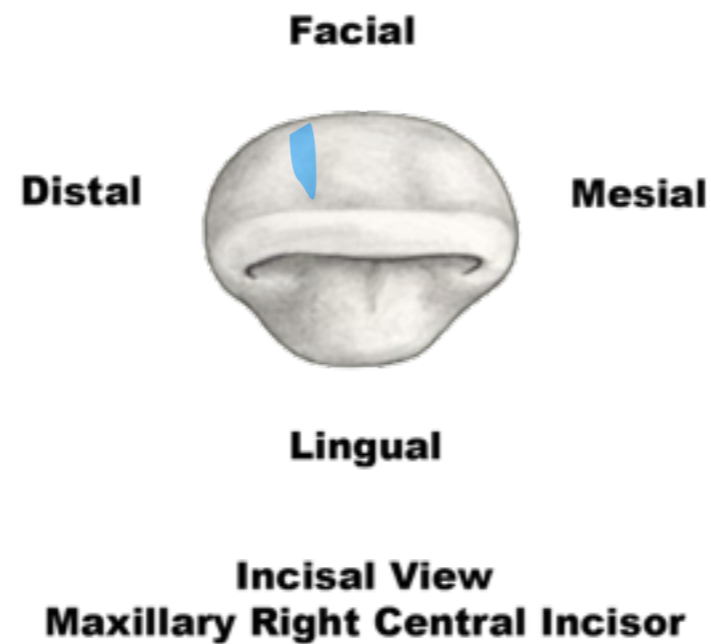

F.D.I. 11
Universal 8
Palmer 11

Anatomical Landmarks

Maxillary Right Central Incisor

incisal ridge

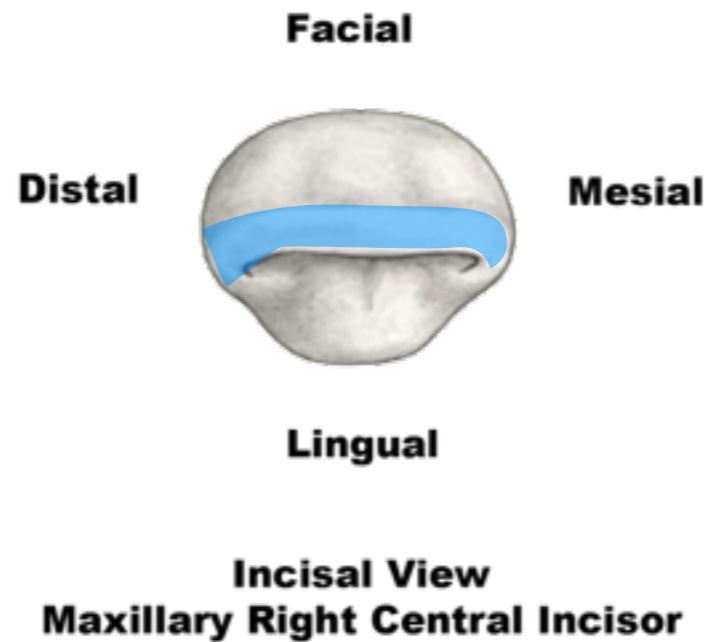

F.D.I. 11
Universal 8
Palmer 11

Anatomical Landmarks

Maxillary Right Central Incisor

mesial marginal ridge

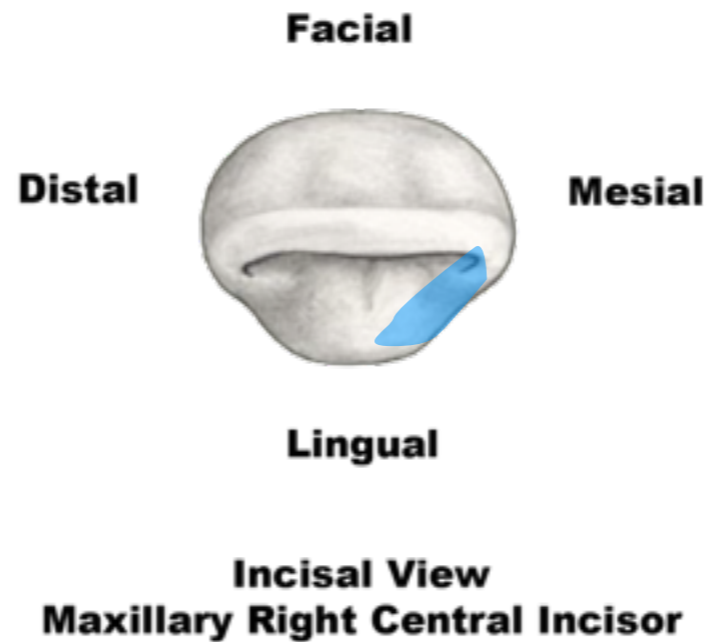

F.D.I. 11
Universal 8
Palmer 11

Anatomical Landmarks

Maxillary Right Central Incisor

distal marginal ridge

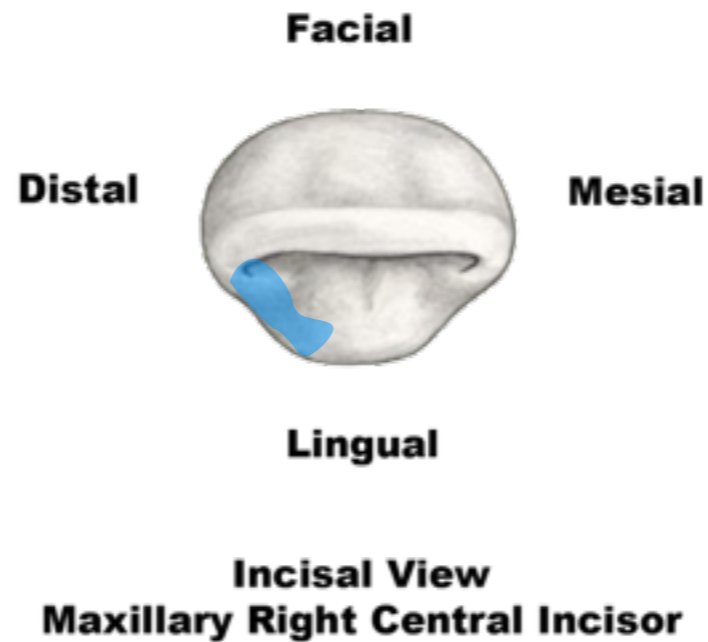

F.D.I. | I
Universal 8
Palmer 1

Anatomical Landmarks

Maxillary Right Central Incisor

cingulum

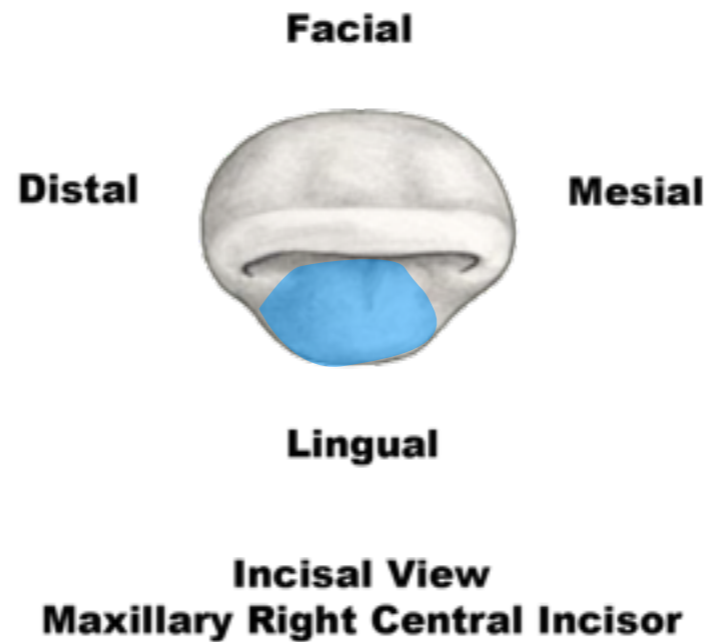

F.D.I. | I
Universal 8
Palmer 1

Anatomical Landmarks

Maxillary Right Central Incisor

lingual fossa



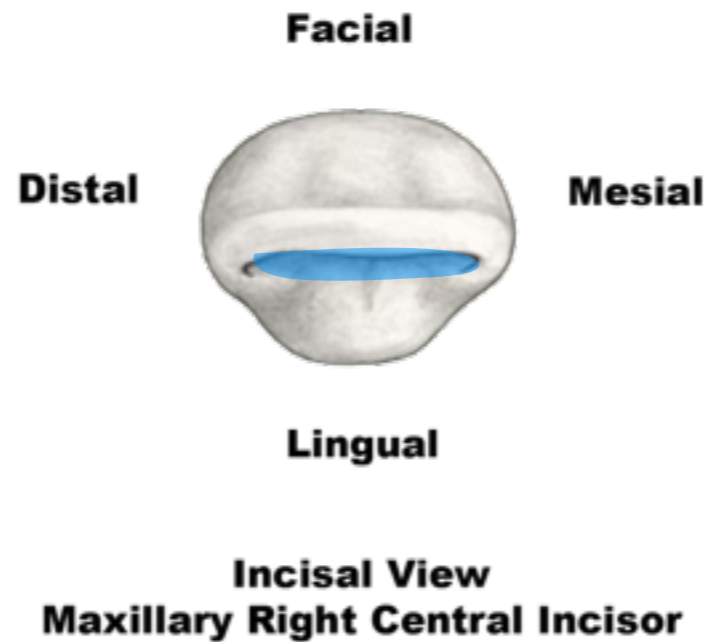

F.D.I. 11
Universal 8
Palmer 11