Anatomical Landmarks

Maxillary Right Central Incisor

anatomical crown

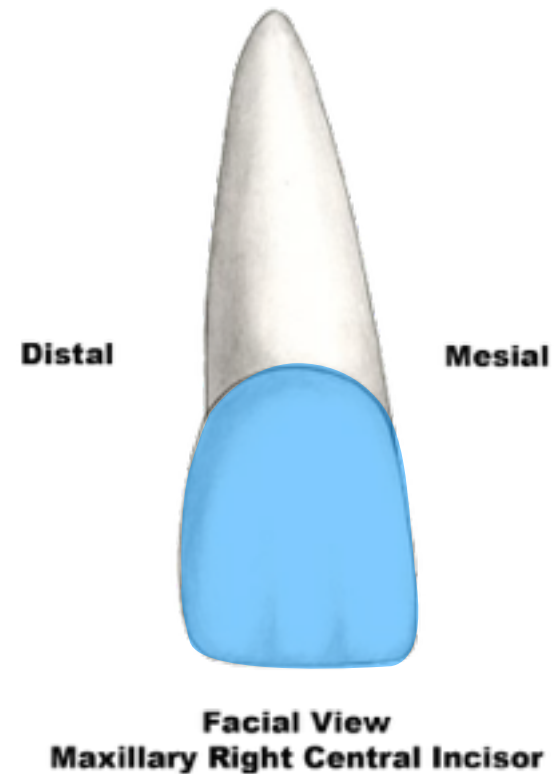

F.D.I. | I
Universal 8
Palmer 1

Anatomical Landmarks

Maxillary Right Central Incisor

cervical line or
cemento-enamel
junction or CEJ



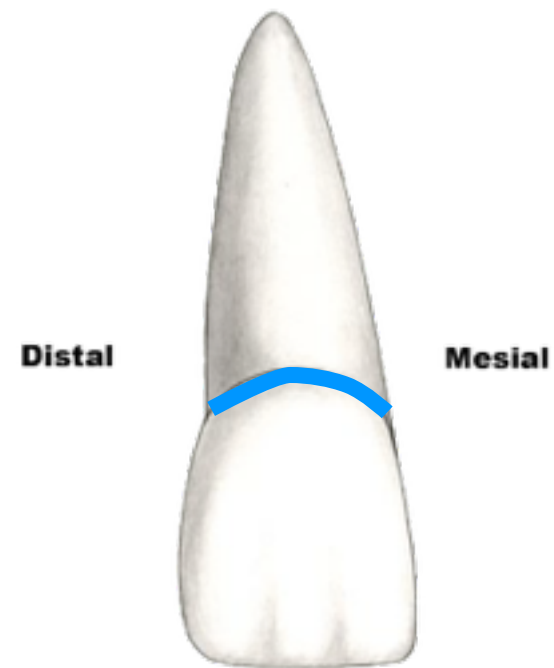

Facial View
Maxillary Right Central Incisor

F.D.I. 11
Universal 8
Palmer 11

Anatomical Landmarks

Maxillary Right Central Incisor

anatomical root



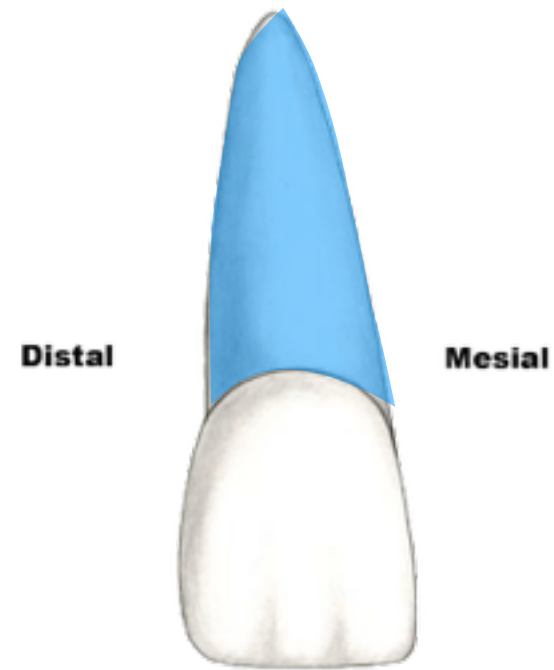

Facial View
Maxillary Right Central Incisor

F.D.I. | I
Universal 8
Palmer 1

Anatomical Landmarks

Maxillary Right Central Incisor

apex of root

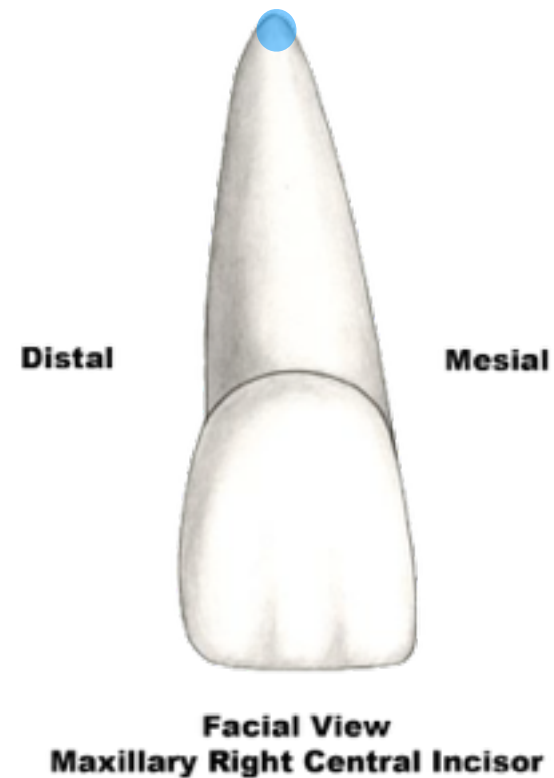

F.D.I. | I
Universal 8
Palmer 1

Anatomical Landmarks

Maxillary Right Central Incisor

middle labial lobe

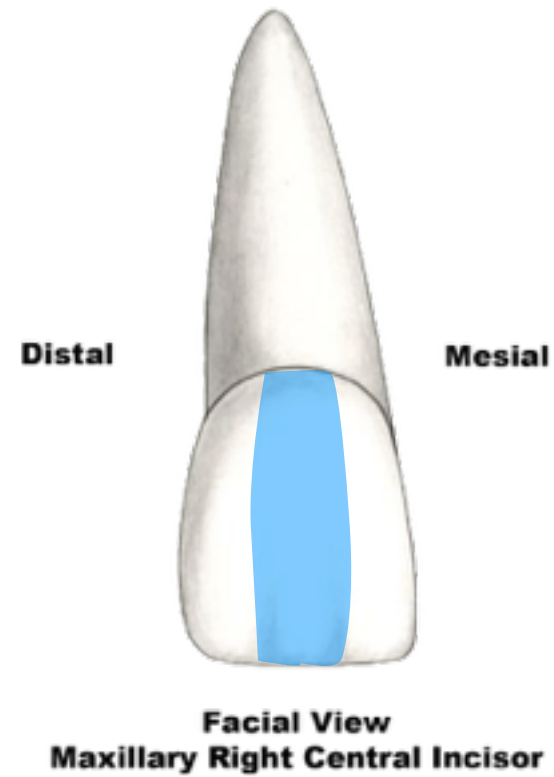

F.D.I. 11
Universal 8
Palmer 11

Anatomical Landmarks

Maxillary Right Central Incisor

mesiolabial lobe

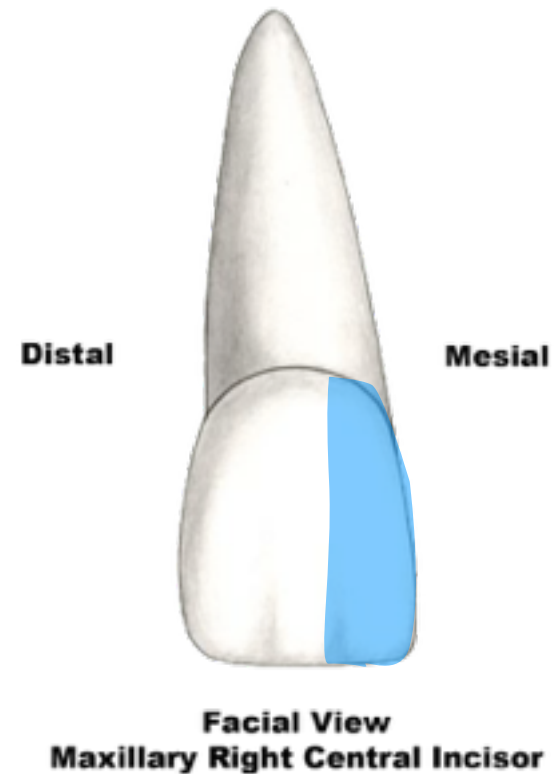

F.D.I. 11
Universal 8
Palmer 11

Anatomical Landmarks

Maxillary Right Central Incisor

distolabial lobe



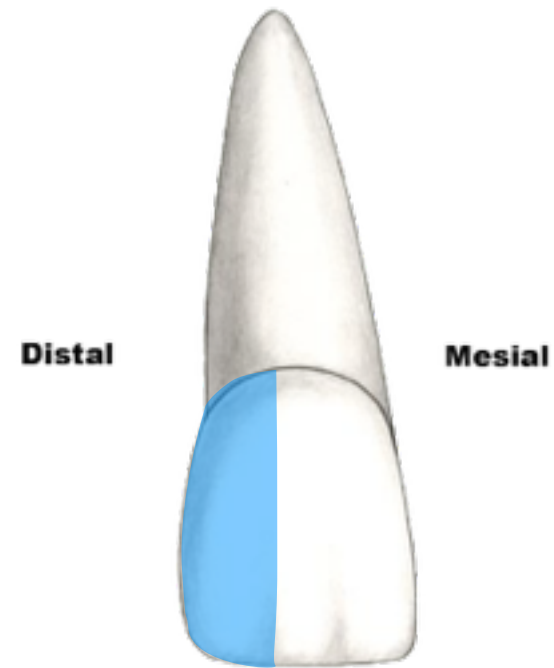

Facial View
Maxillary Right Central Incisor

F.D.I. | I
Universal 8
Palmer 1

Anatomical Landmarks

Maxillary Right Central Incisor

labial crest of
curvature

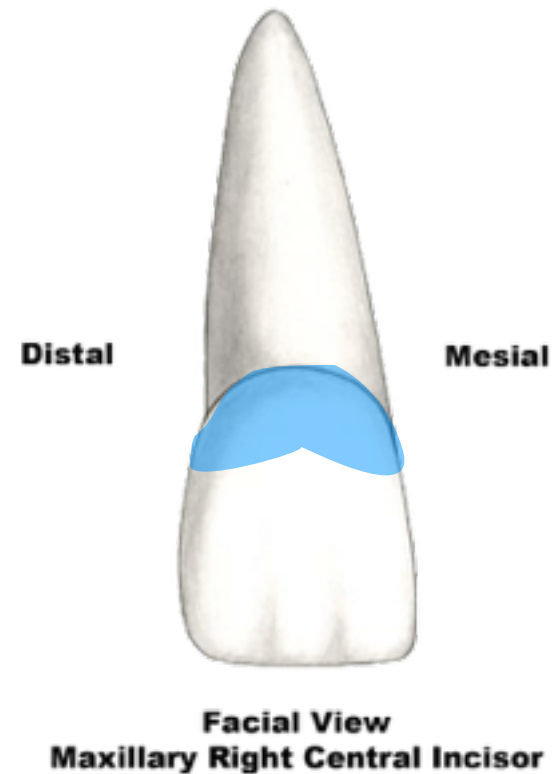

F.D.I. | I
Universal 8
Palmer 1

Anatomical Landmarks

Maxillary Right Central Incisor

mesiolabial
developmental
depression



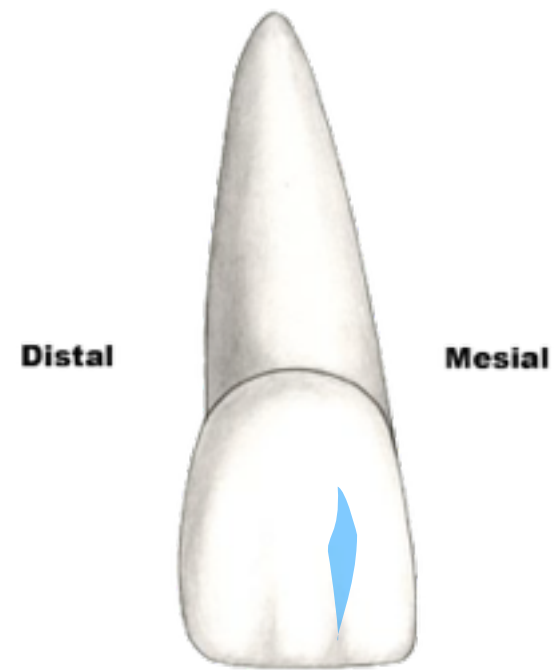

Facial View
Maxillary Right Central Incisor

F.D.I. 11
Universal 8
Palmer 11

Anatomical Landmarks

Maxillary Right Central Incisor

distolabial
developmental
depression



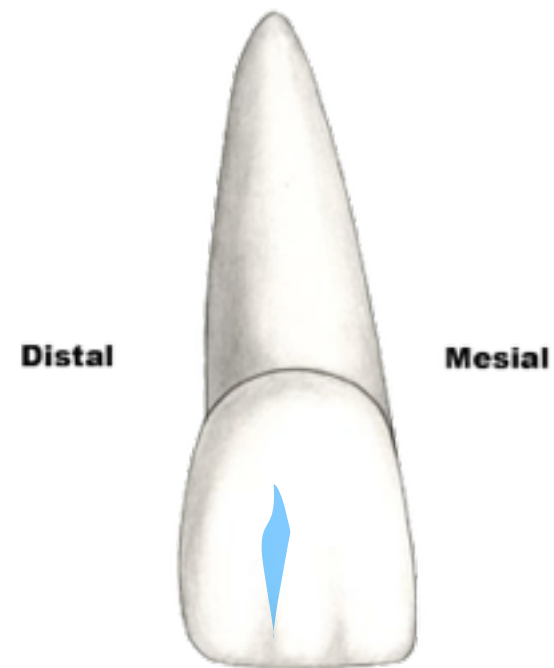

Facial View
Maxillary Right Central Incisor

F.D.I. 11
Universal 8
Palmer 11

Anatomical Landmarks

Maxillary Right Central Incisor

mesial crest of
curvature

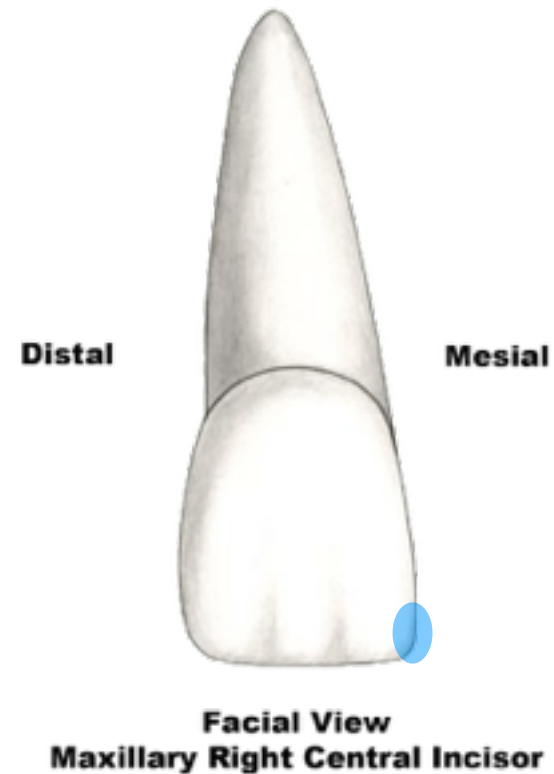

F.D.I. 11
Universal 8
Palmer 11

Anatomical Landmarks

Maxillary Right Central Incisor

distal crest of
curvature

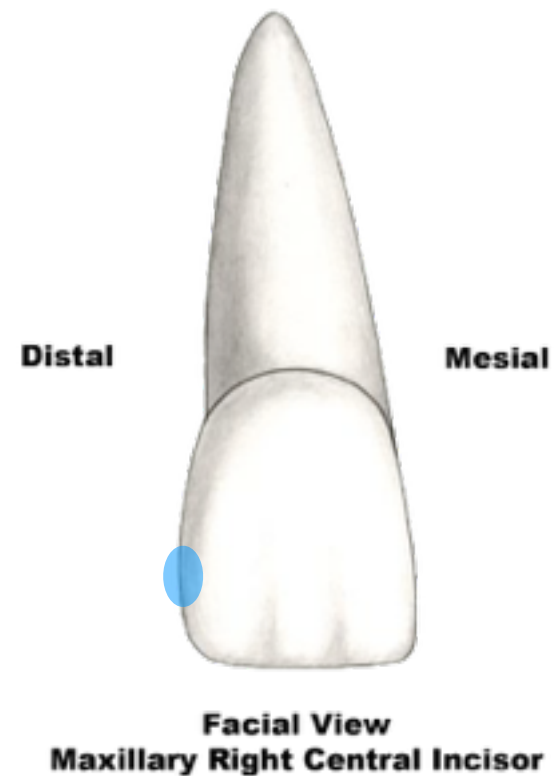

F.D.I. 11
Universal 8
Palmer 11

Anatomical Landmarks

Maxillary Right Central Incisor

incisal ridge



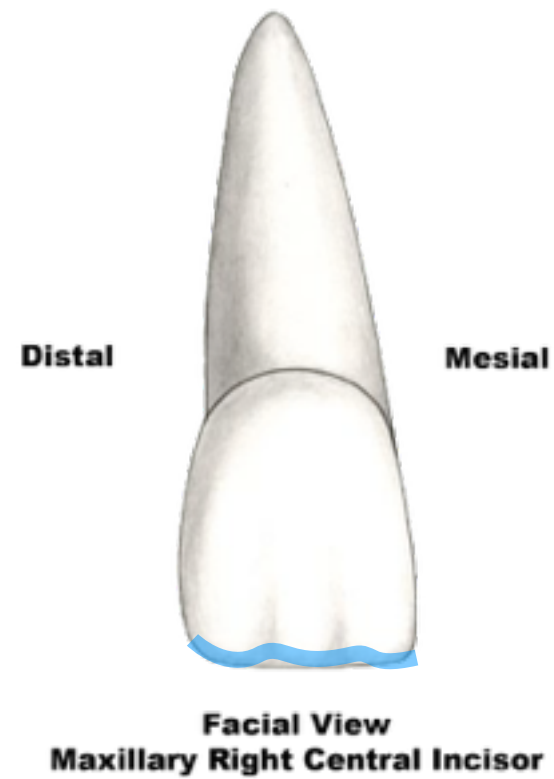

F.D.I. 11
Universal 8
Palmer 11