Anatomical Landmarks

Maxillary Right Central Incisor

anatomical crown

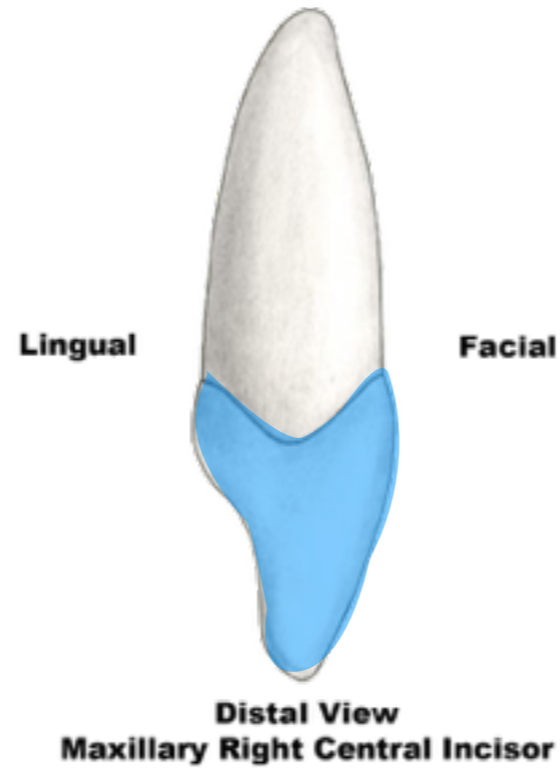

F.D.I. | I
Universal 8
Palmer 1

Anatomical Landmarks

Maxillary Right Central Incisor

**cervical line or
cemento-enamel
junction or CEJ**

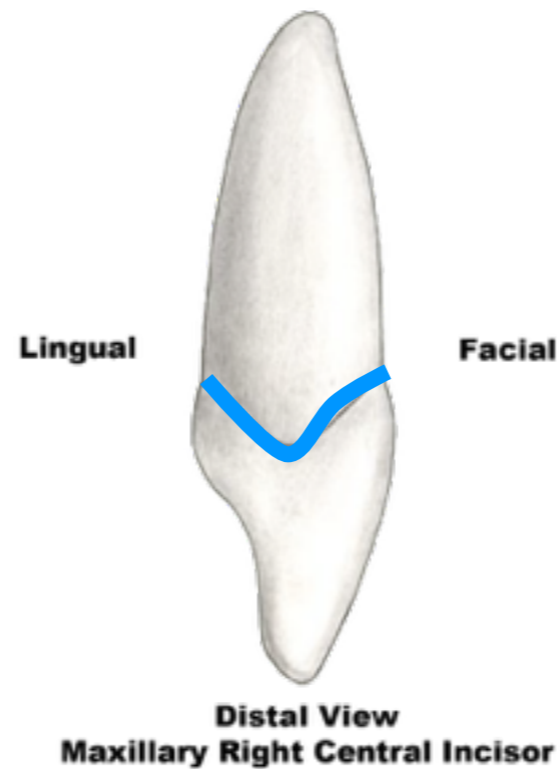

F.D.I. 11
Universal 8
Palmer 11

Anatomical Landmarks

Maxillary Right Central Incisor

anatomical root

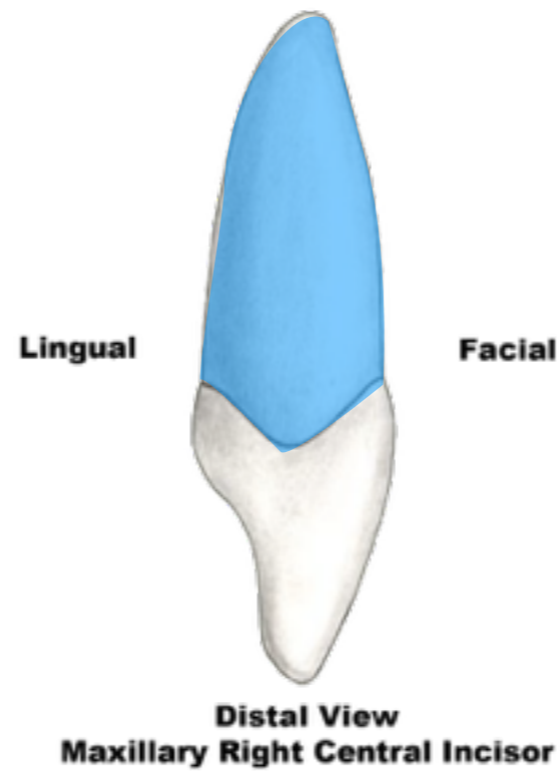

F.D.I. 11
Universal 8
Palmer 11

Anatomical Landmarks

Maxillary Right Central Incisor

distolabial lobe

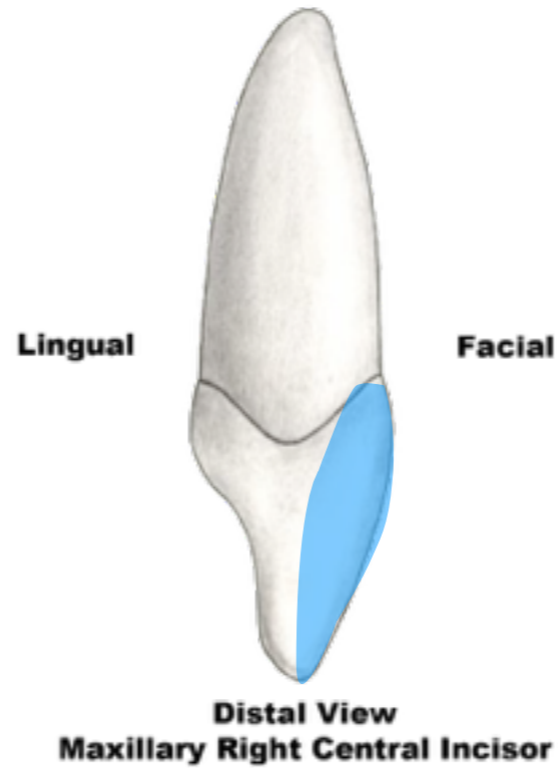

F.D.I. 11
Universal 8
Palmer 11

Anatomical Landmarks

Maxillary Right Central Incisor

labial crest of
curvature

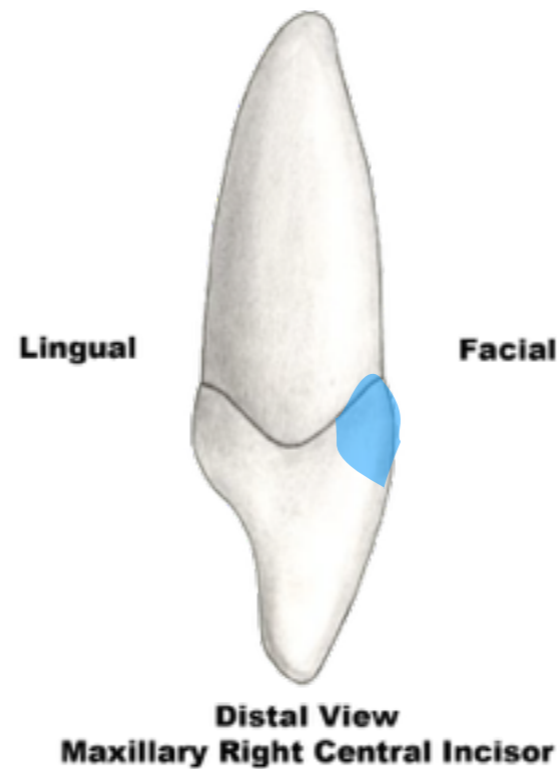

F.D.I. 11
Universal 8
Palmer 11

Anatomical Landmarks

Maxillary Right Central Incisor

lingual lobe

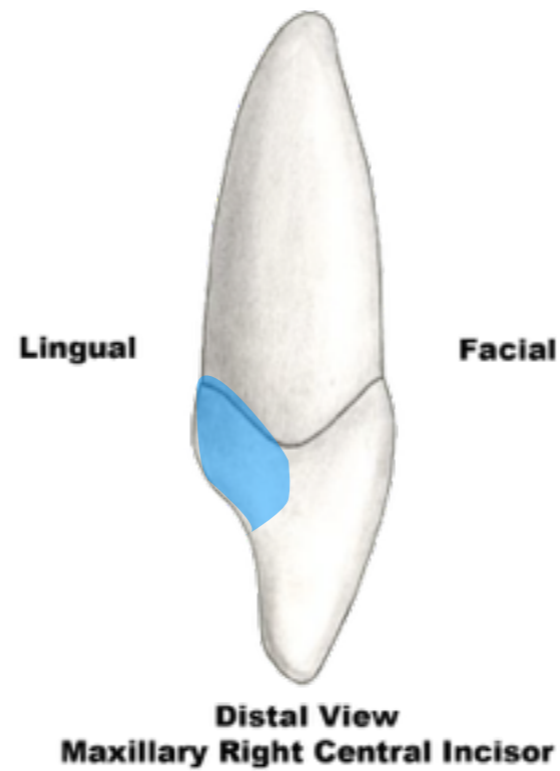

F.D.I. | I
Universal 8
Palmer 1

Anatomical Landmarks

Maxillary Right Central Incisor

lingual crest of
curvature

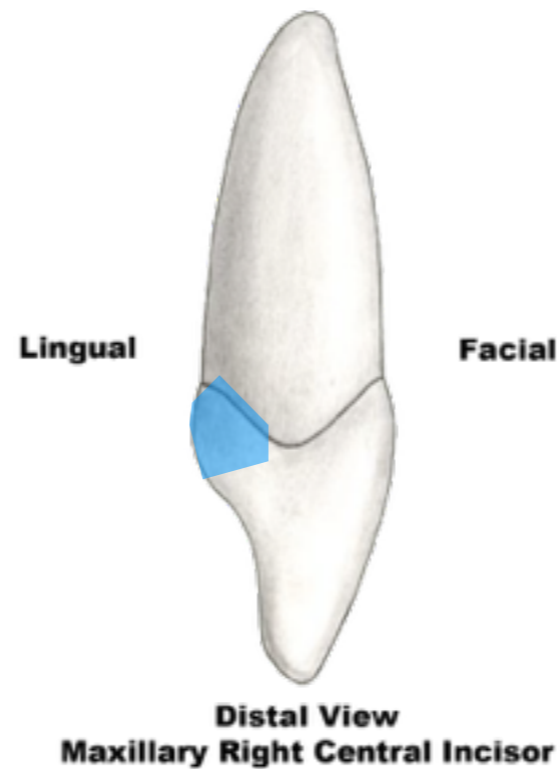

F.D.I. 11
Universal 8
Palmer 11

Anatomical Landmarks

Maxillary Right Central Incisor

distal crest of
curvature

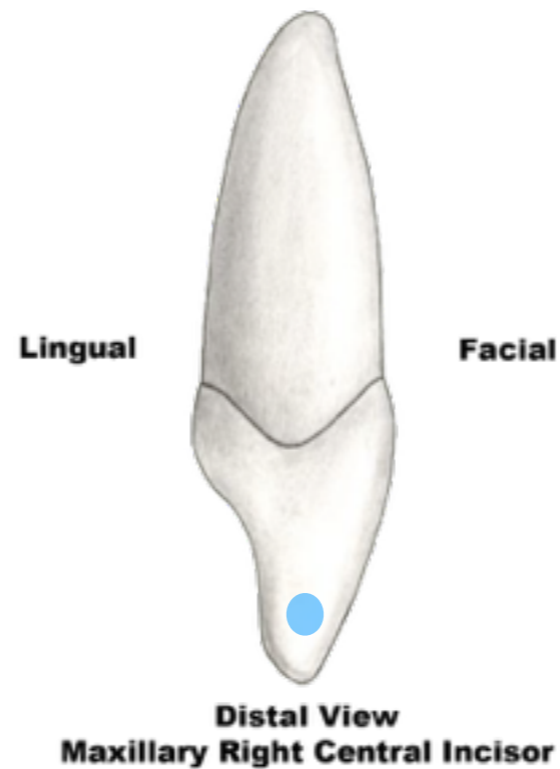

F.D.I. 11
Universal 8
Palmer 11

Anatomical Landmarks

Maxillary Right Central Incisor

distal marginal ridge

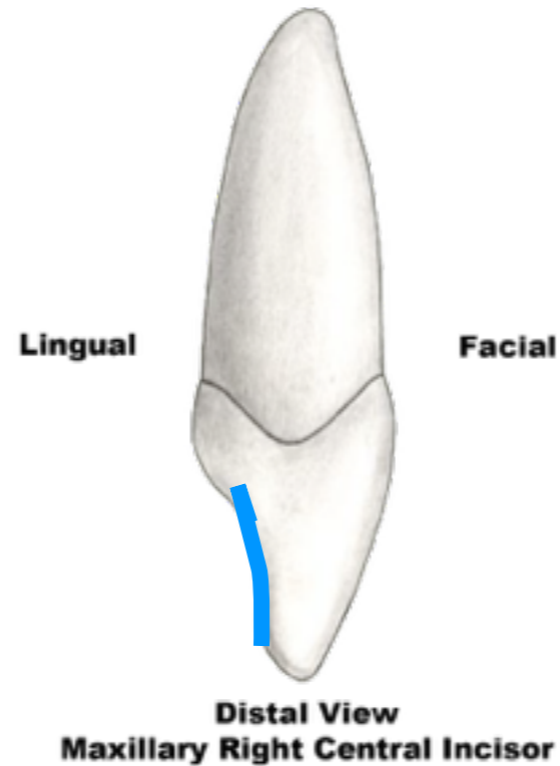

F.D.I. 11
Universal 8
Palmer 11

Anatomical Landmarks

Maxillary Right Central Incisor

incisal ridge



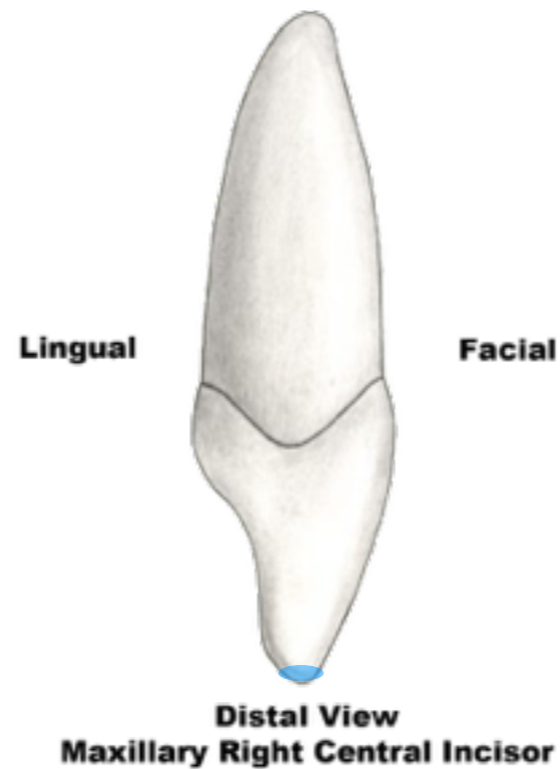

F.D.I. | I
Universal 8
Palmer 1